



FACULTAD DE MEDICINA – UNIVERSIDAD DE CONCEPCION



PATOLOGIA GENERAL

Casos clínico patológicos
HEMATOPATOLOGIA

CASO N° 1

Mujer de 64 años.

Consulta por tumor cervical.

Se interviene quirúrgicamente, extrayéndose un nódulo tumoral ovalado de 4 x 2,3 x 2 cm de diámetro.



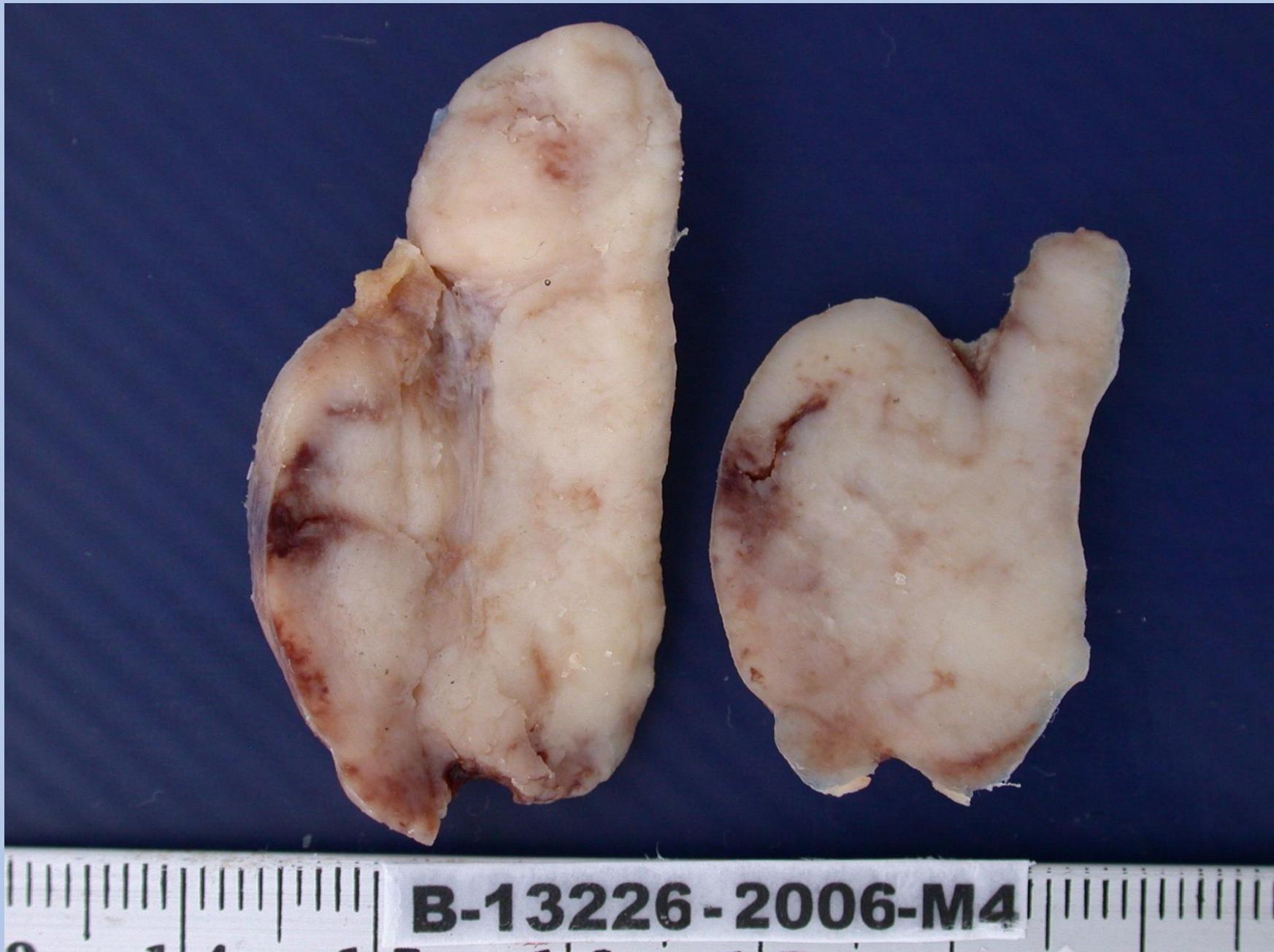

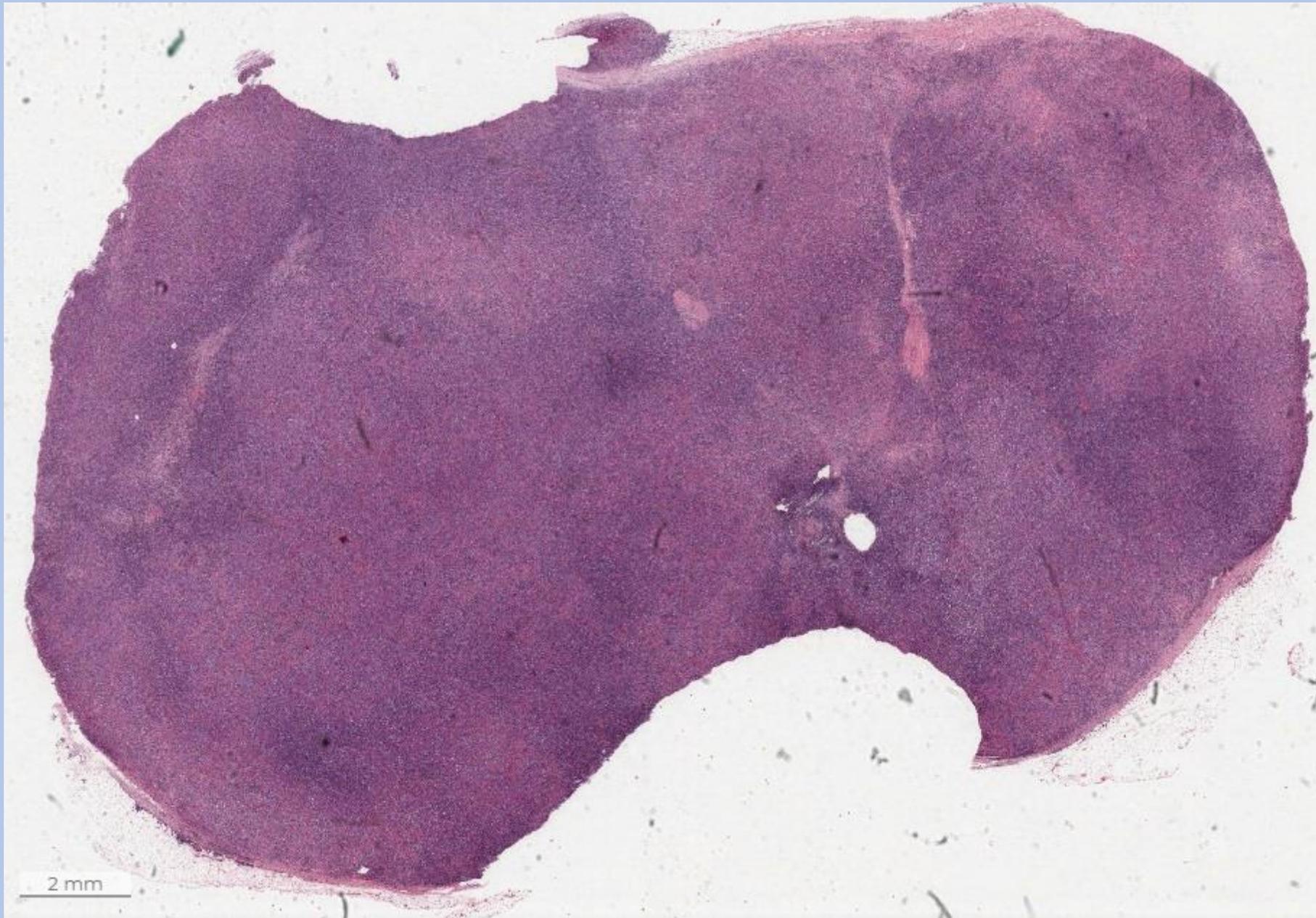

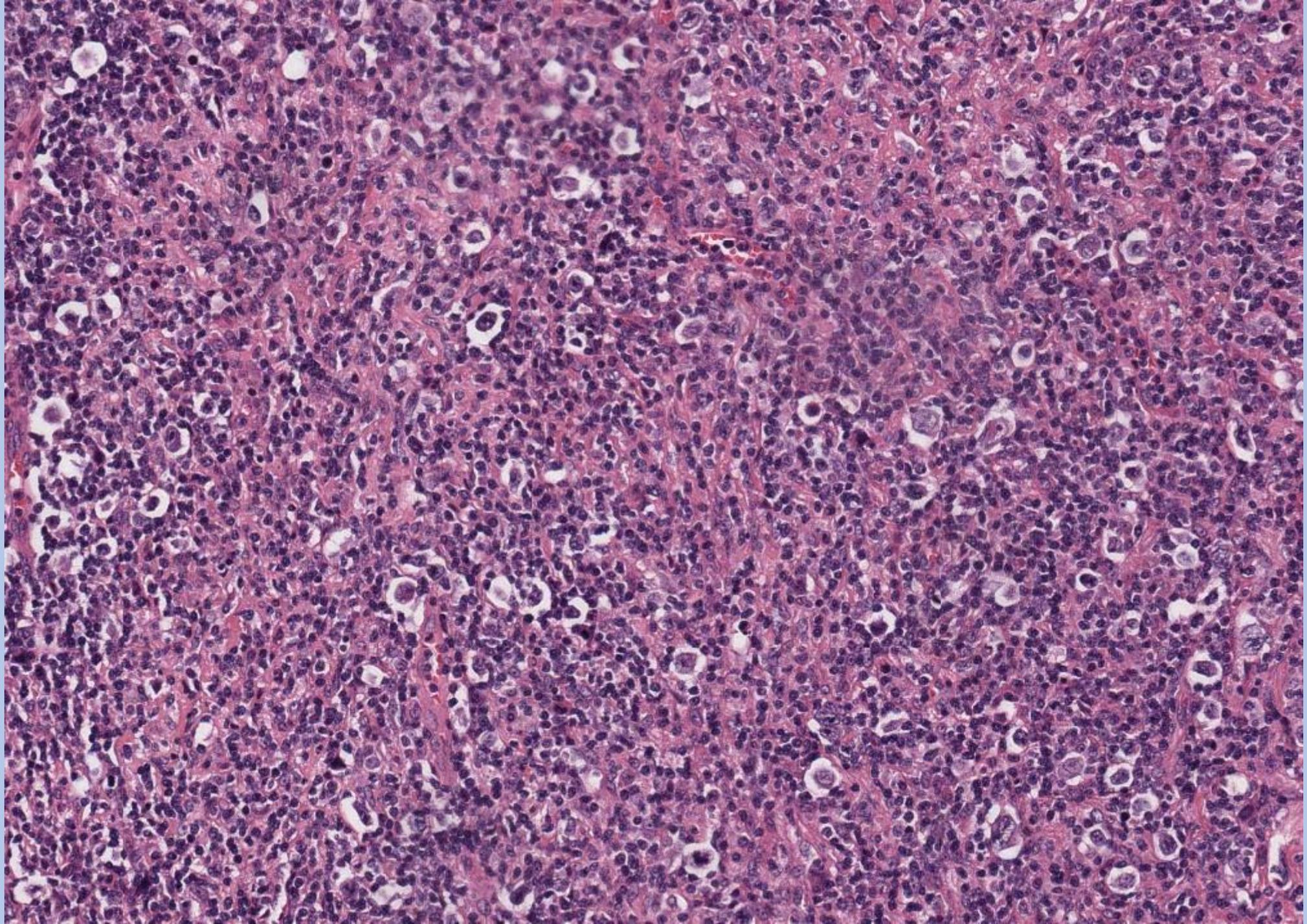

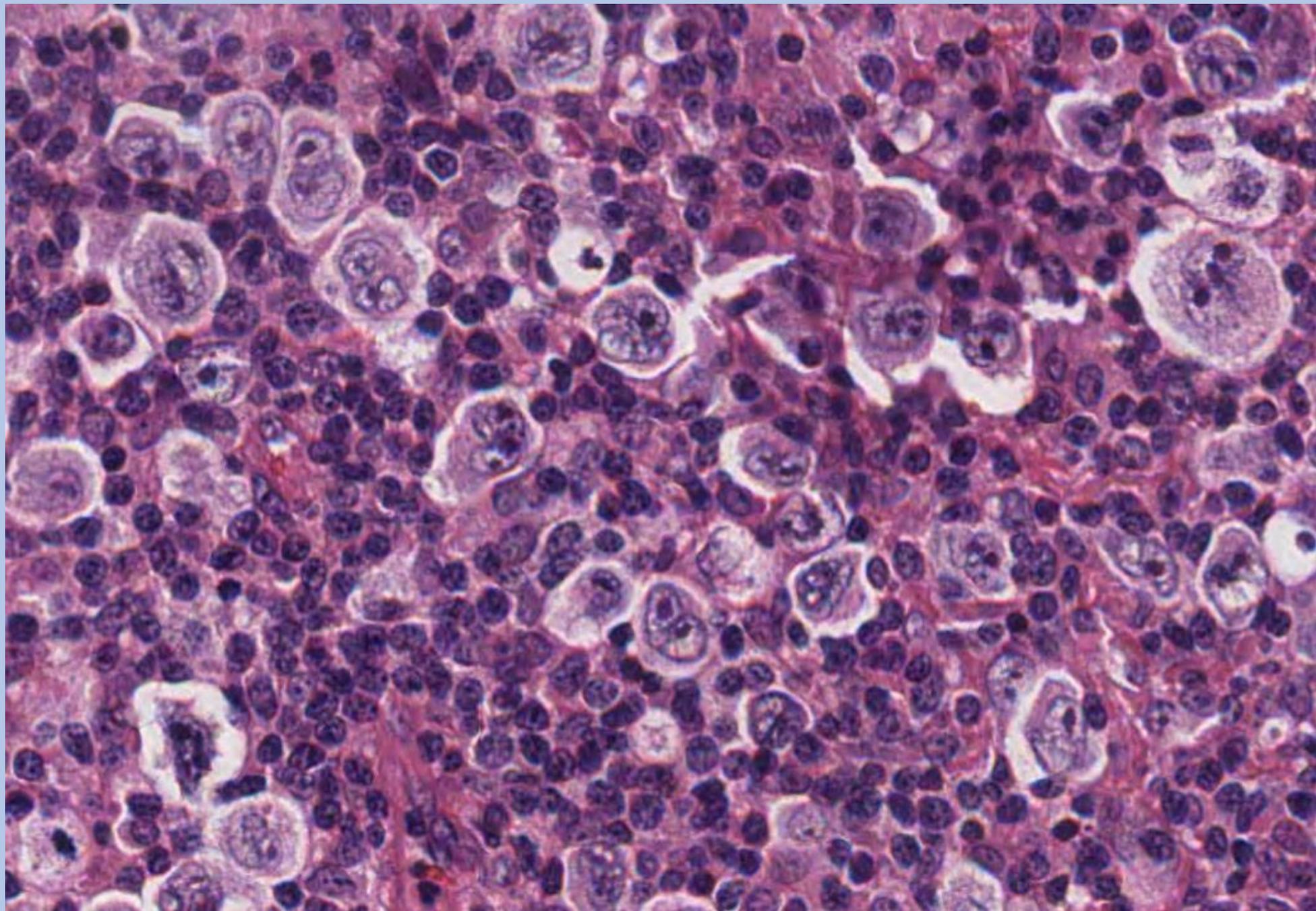

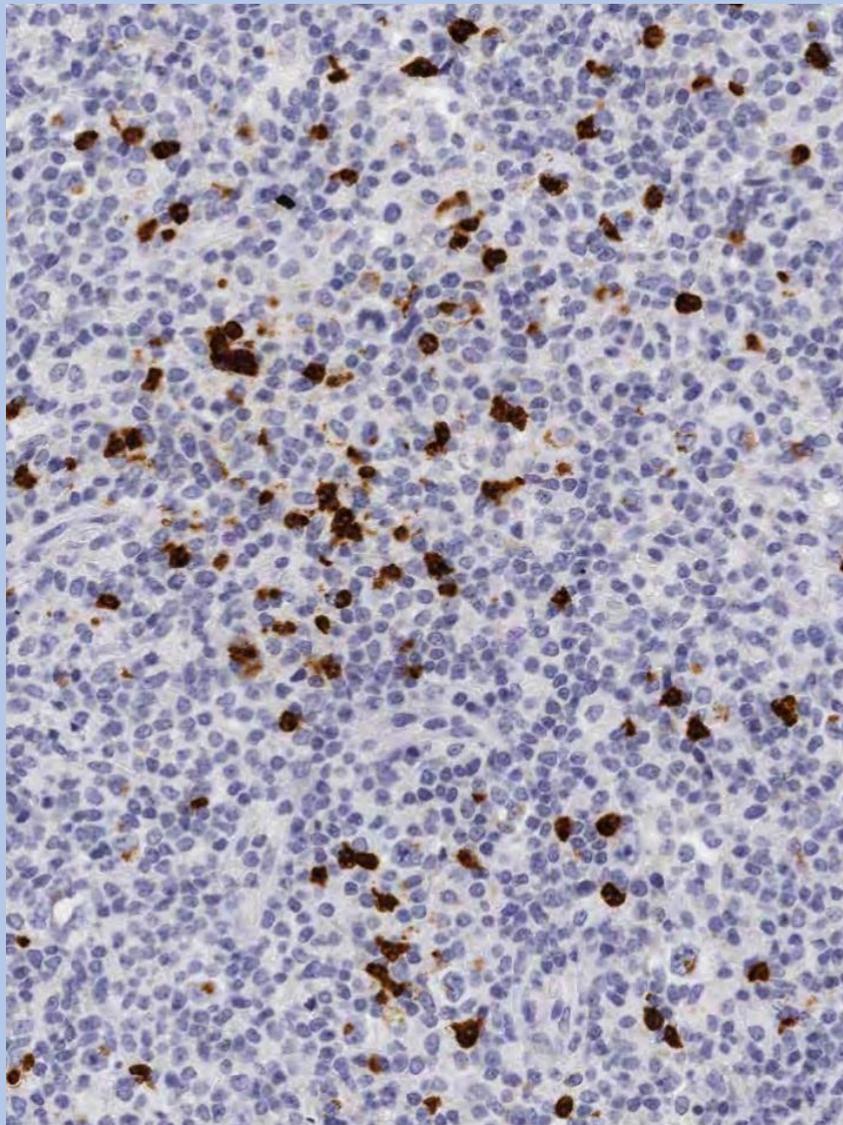

CD15



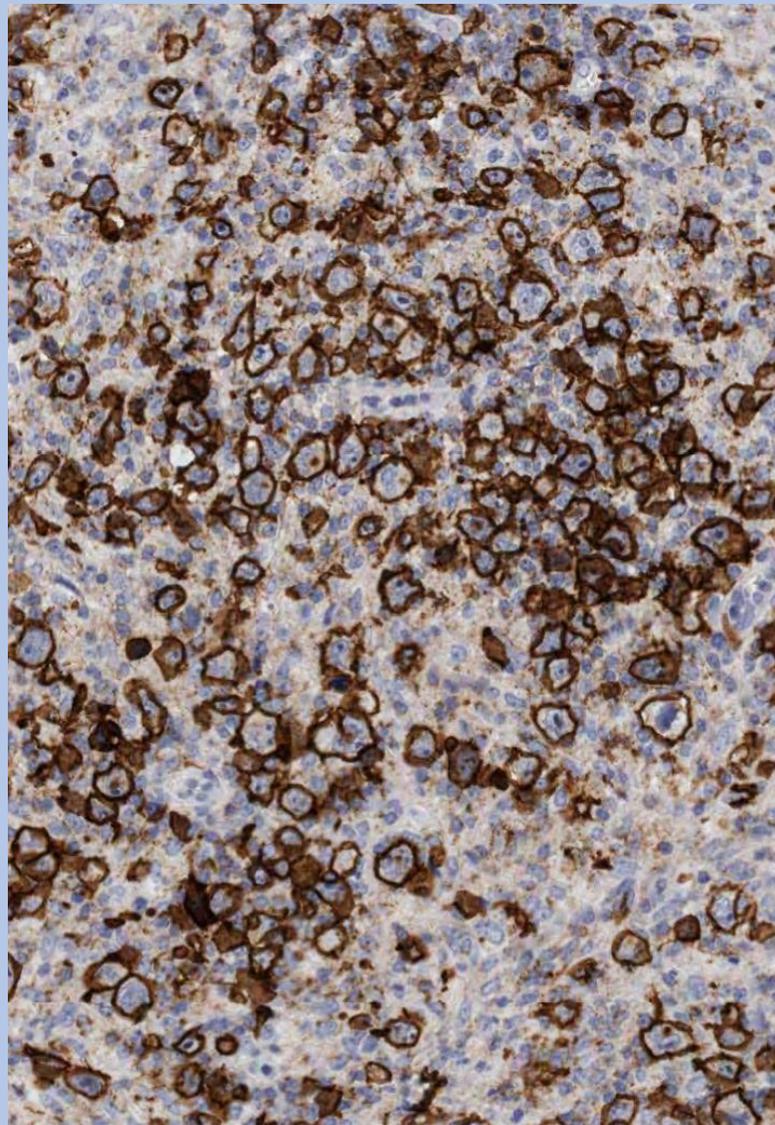

CD20



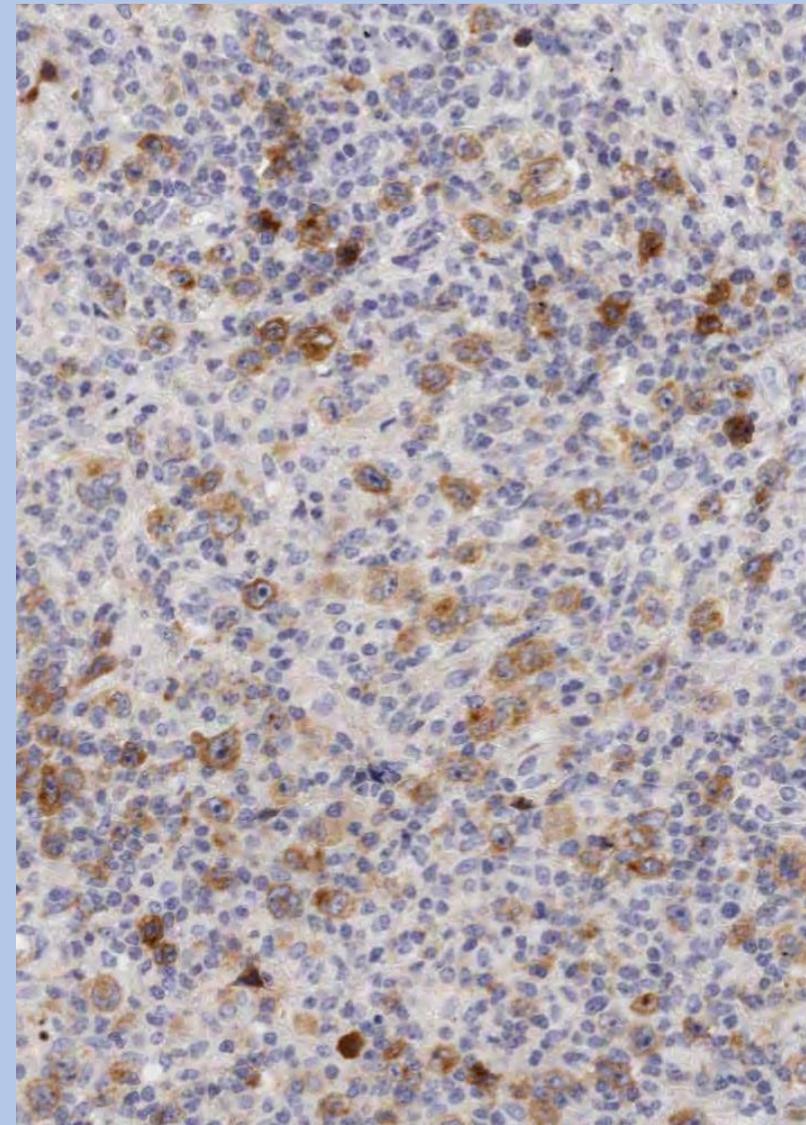

CD30

CASO N° 2

Niño de sexo masculino, de 11 años de edad.

Ha tenido fiebre y dolor axilar.

Al examen físico se detectan lesiones costrosas y pustulares en piel del antebrazo izquierdo y nódulos axilares sensibles del mismo lado.

Se interviene quirúrgicamente, extrayendo nódulo axilar de 1,4 cm.

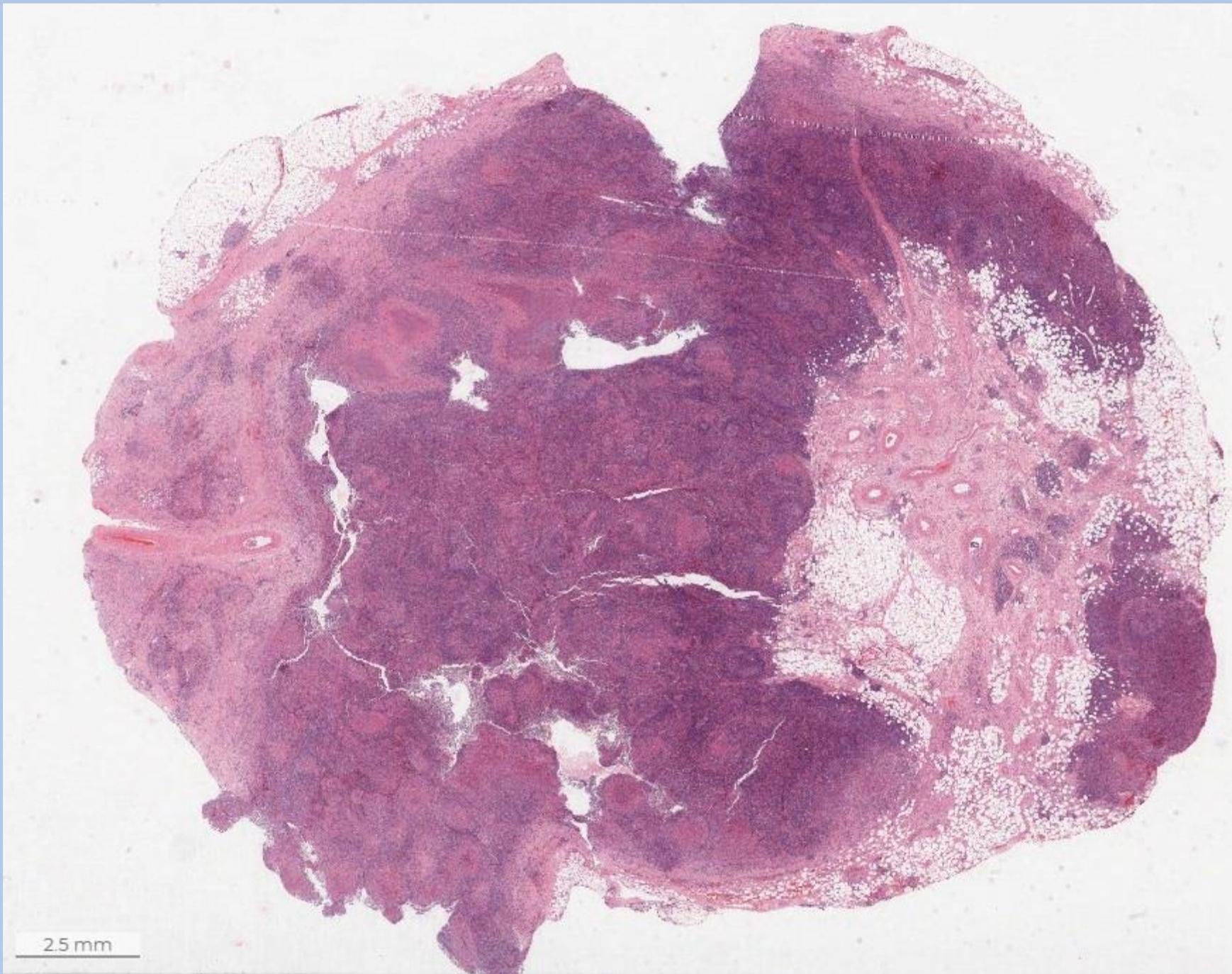

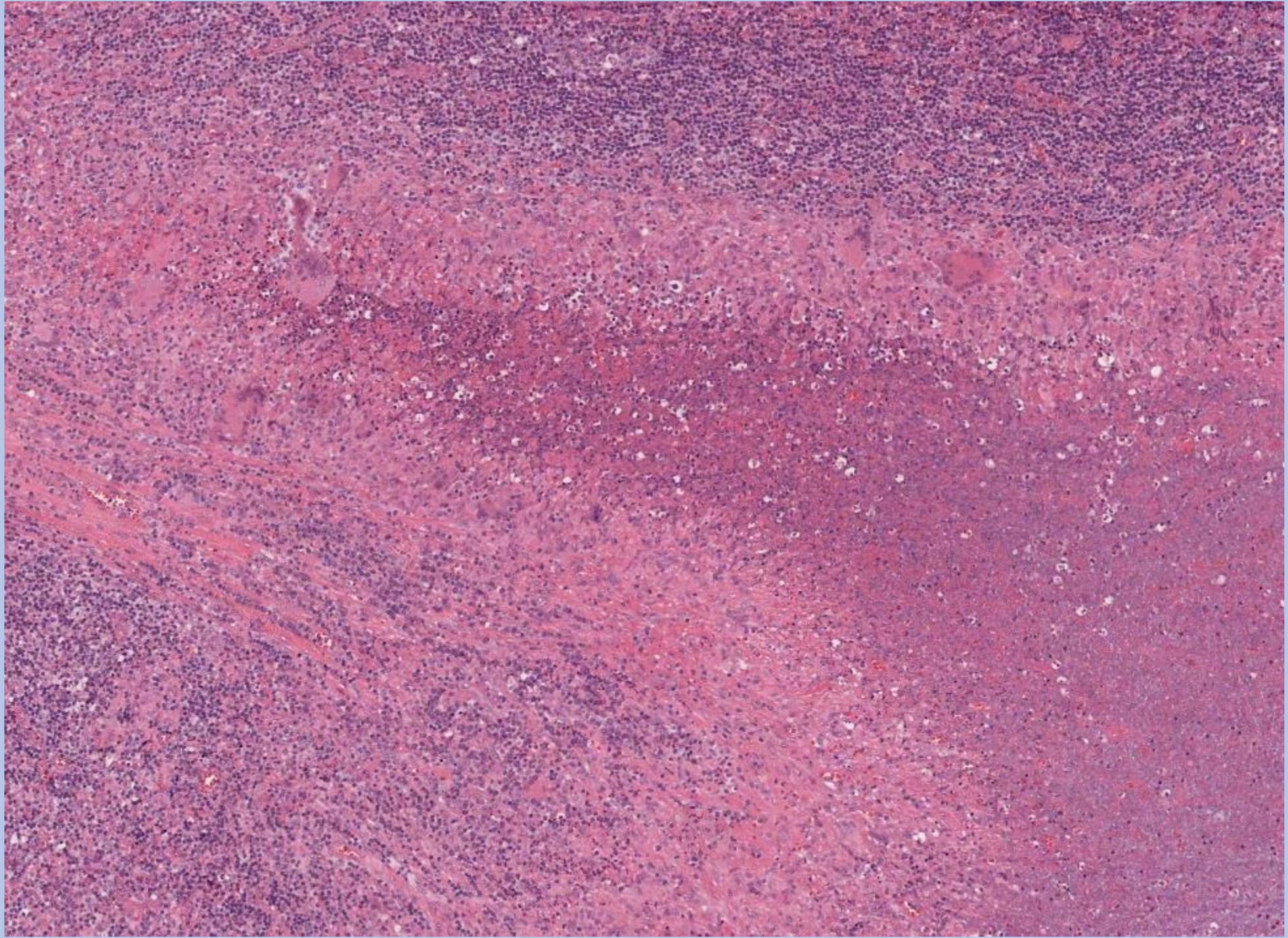

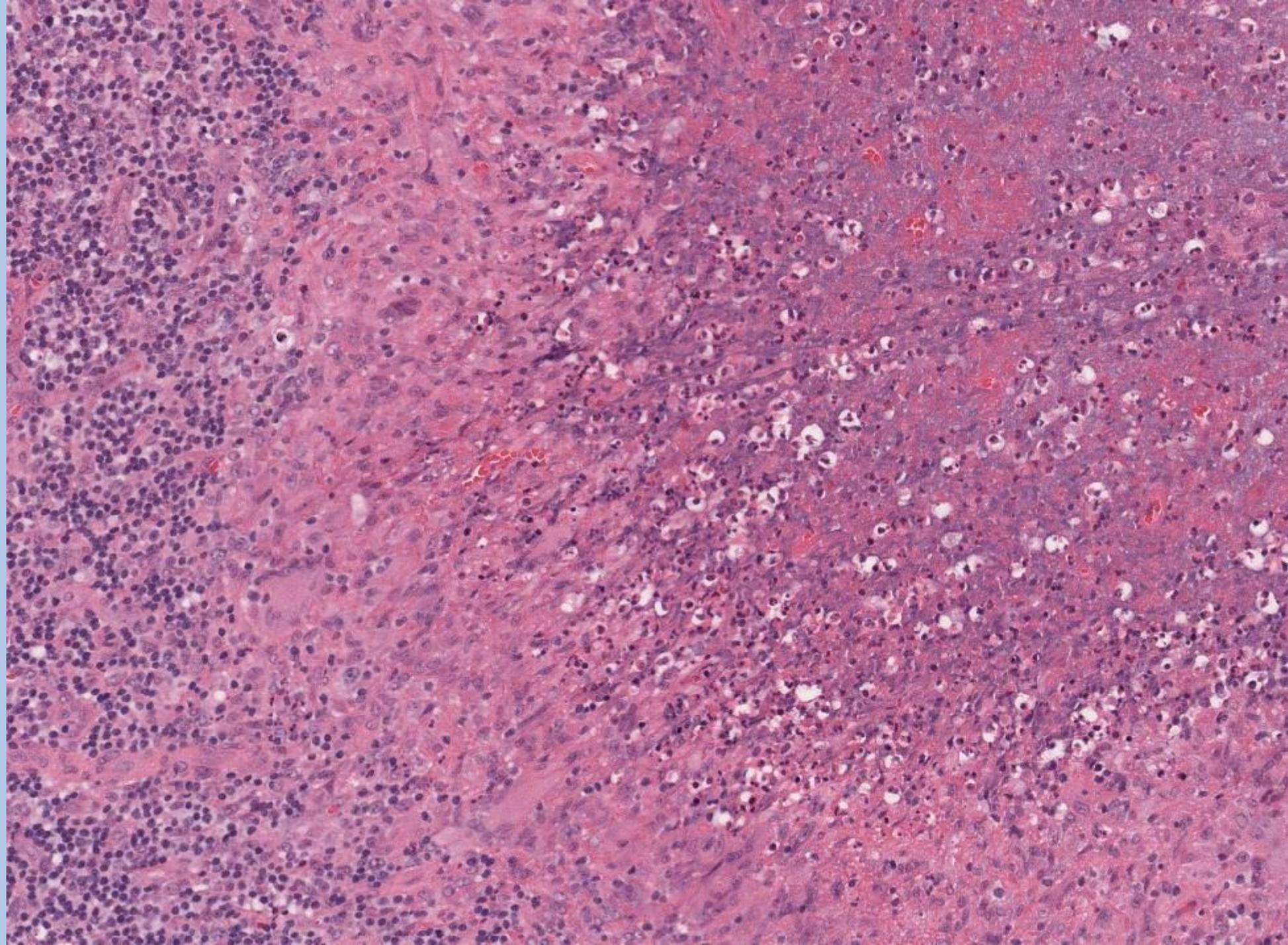

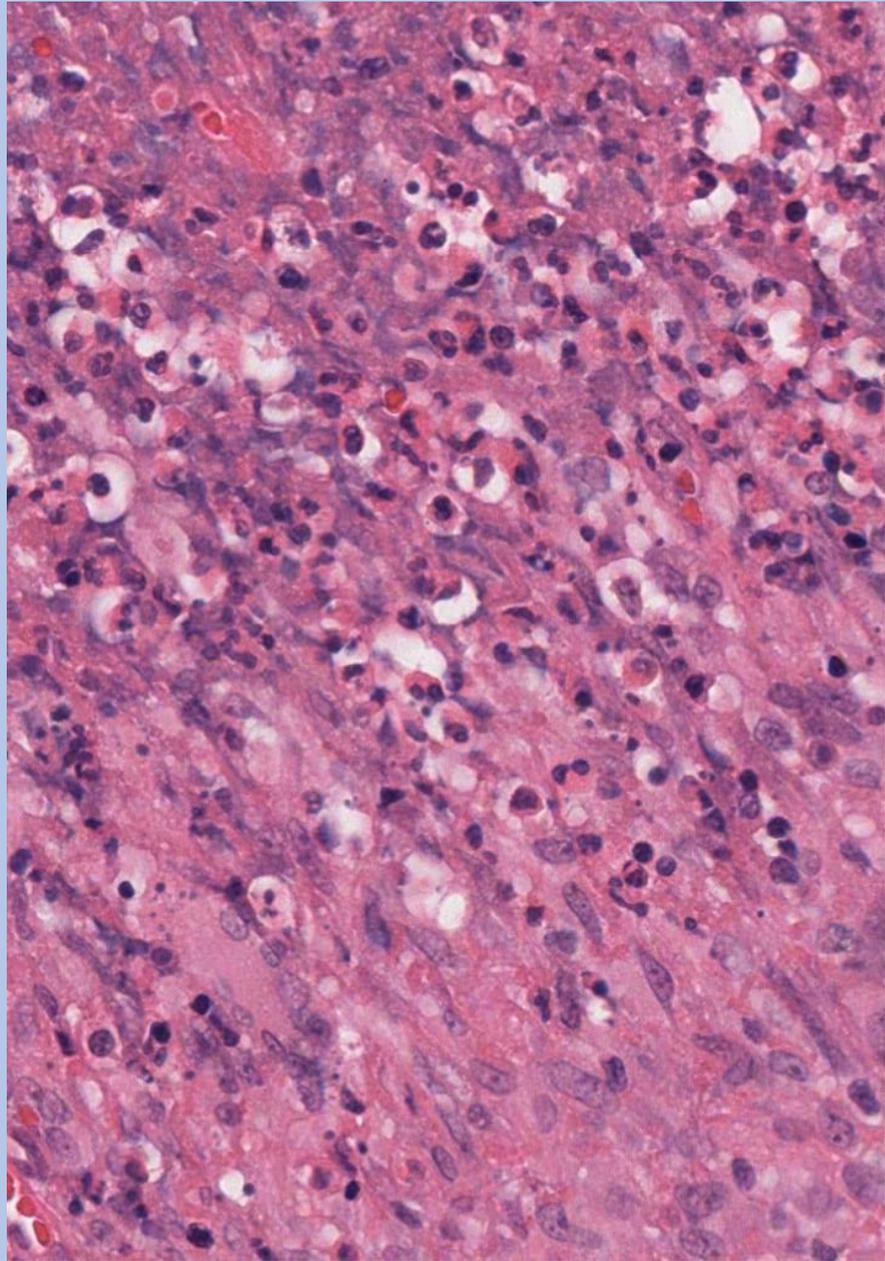

H&E



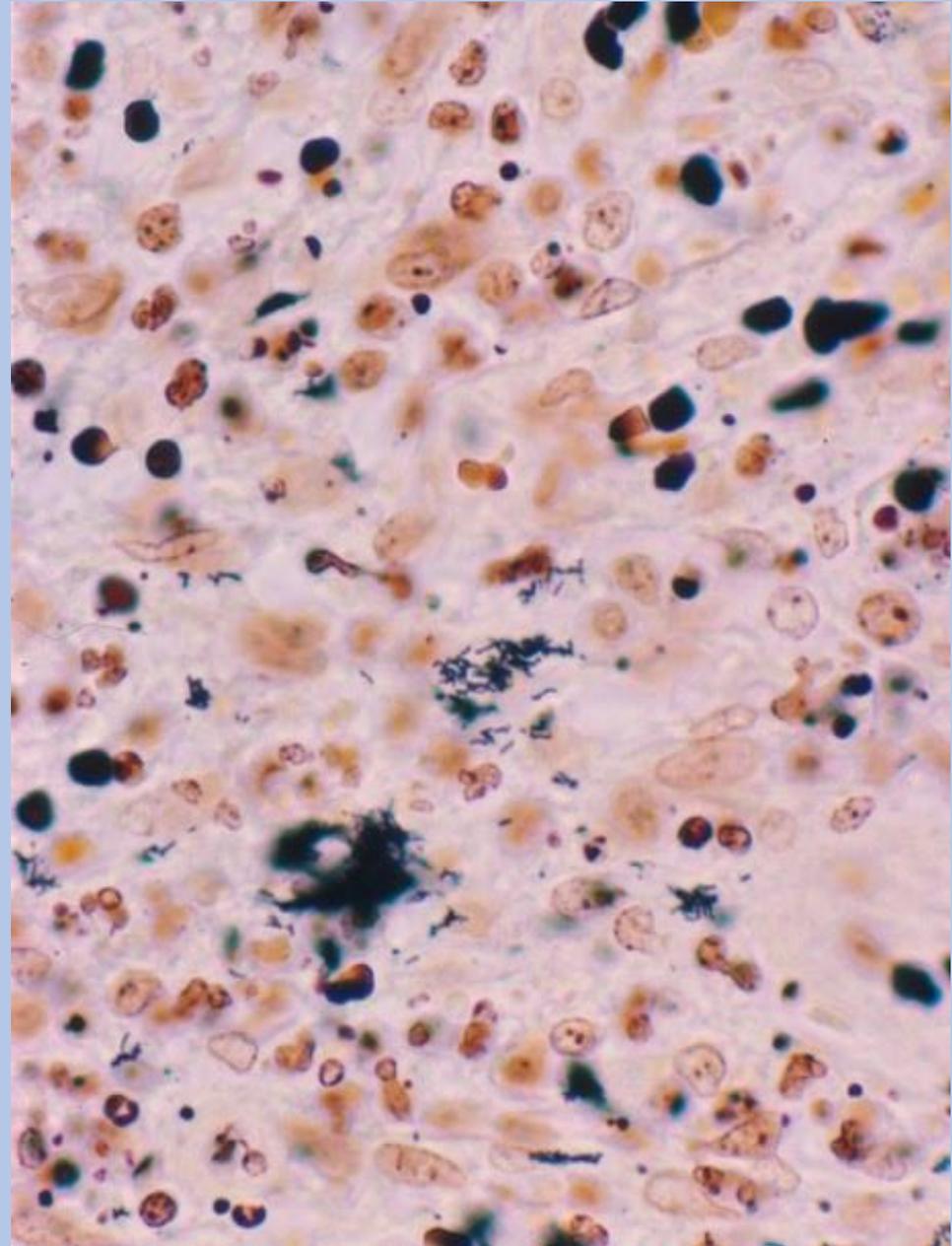

Warthin-Starry

CASO N° 3

Hombre de 65 años.

Consulta por aumento de volumen doloroso inguinal derecho.

Se interviene quirúrgicamente con diagnóstico preoperatorio de hernia inguinal.

En la cirugía se encuentra ganglio linfático aumentado de tamaño que se envía a biopsia.

El ganglio mide 2 x 1,2 cm de diámetro.









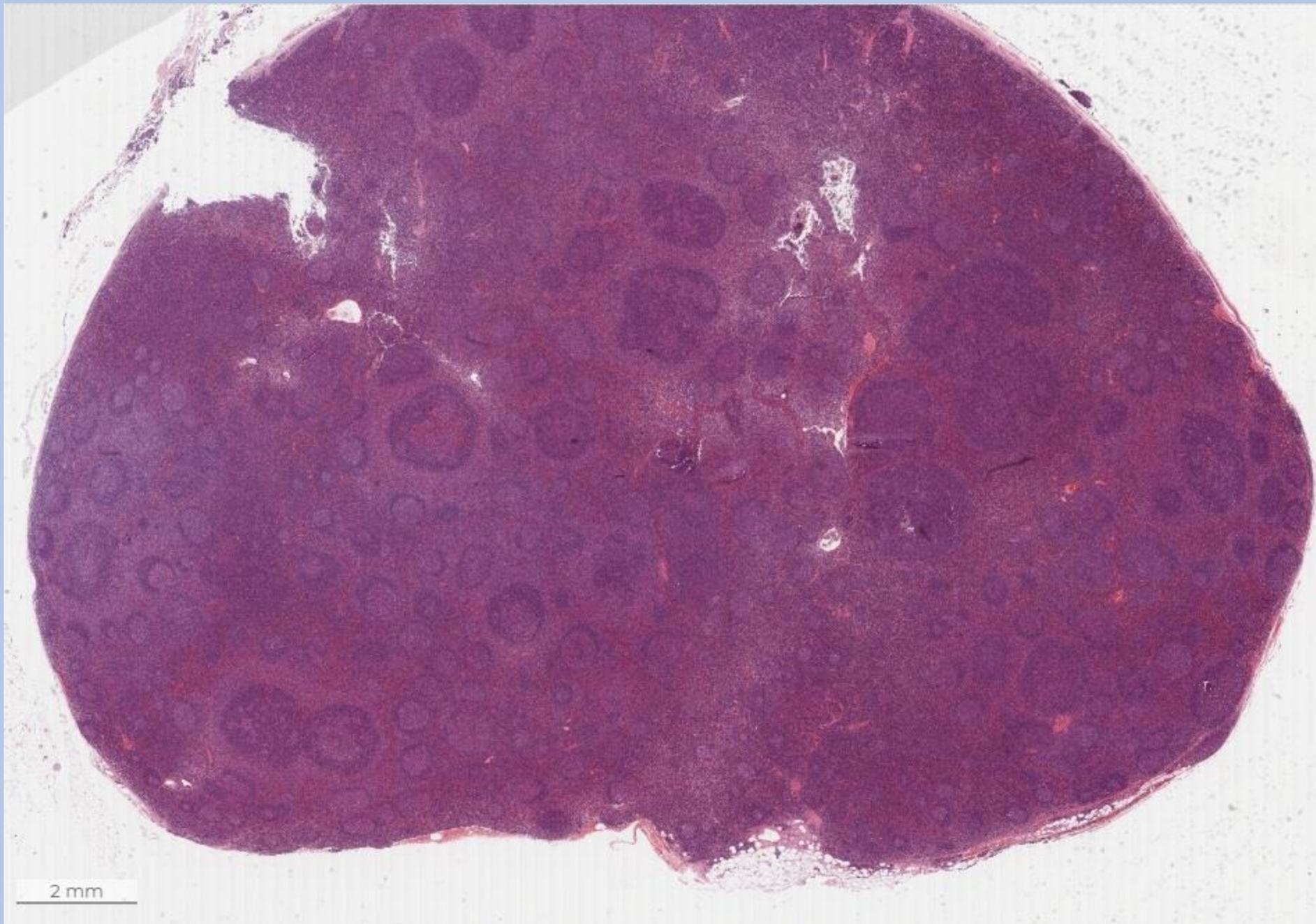

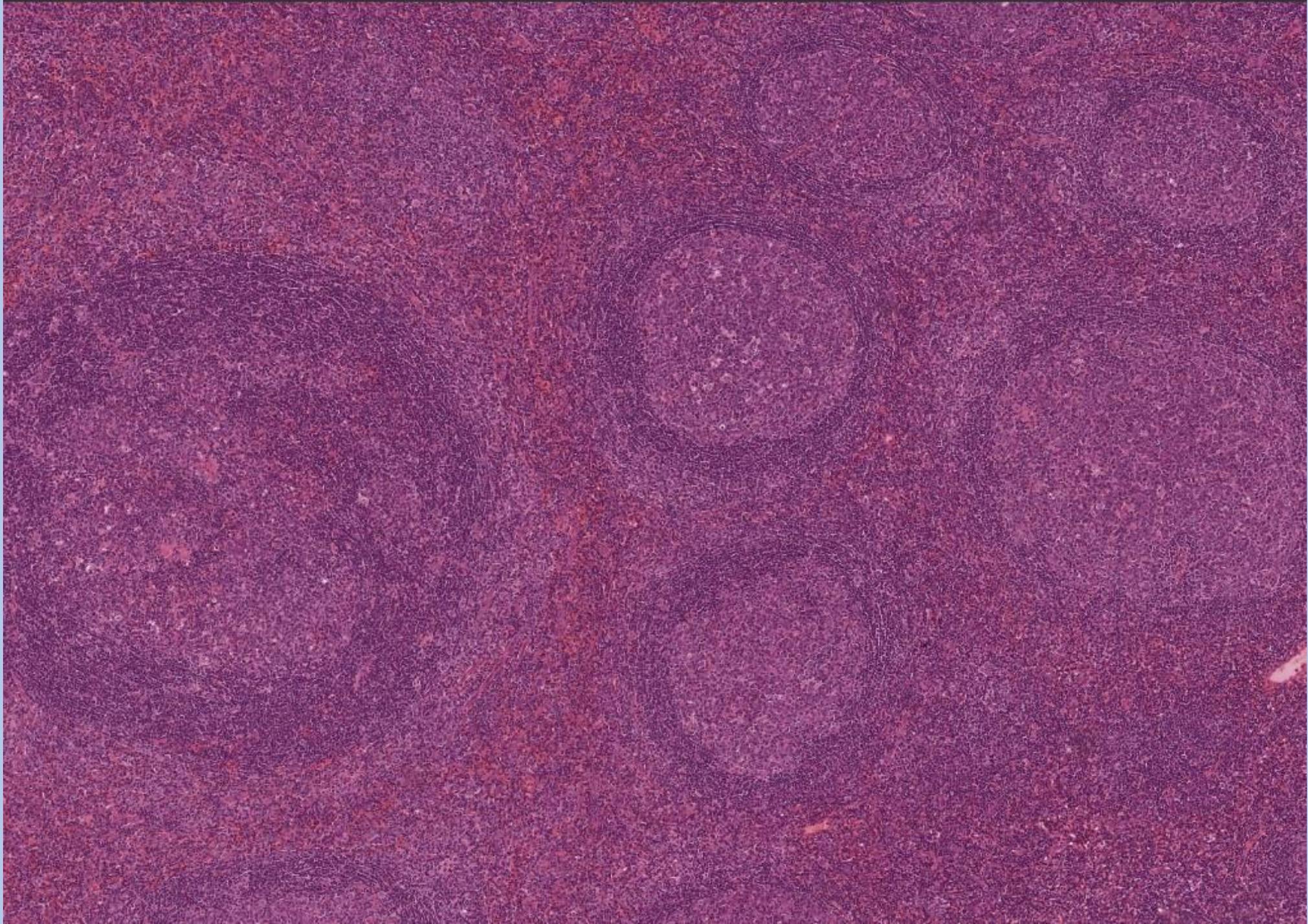

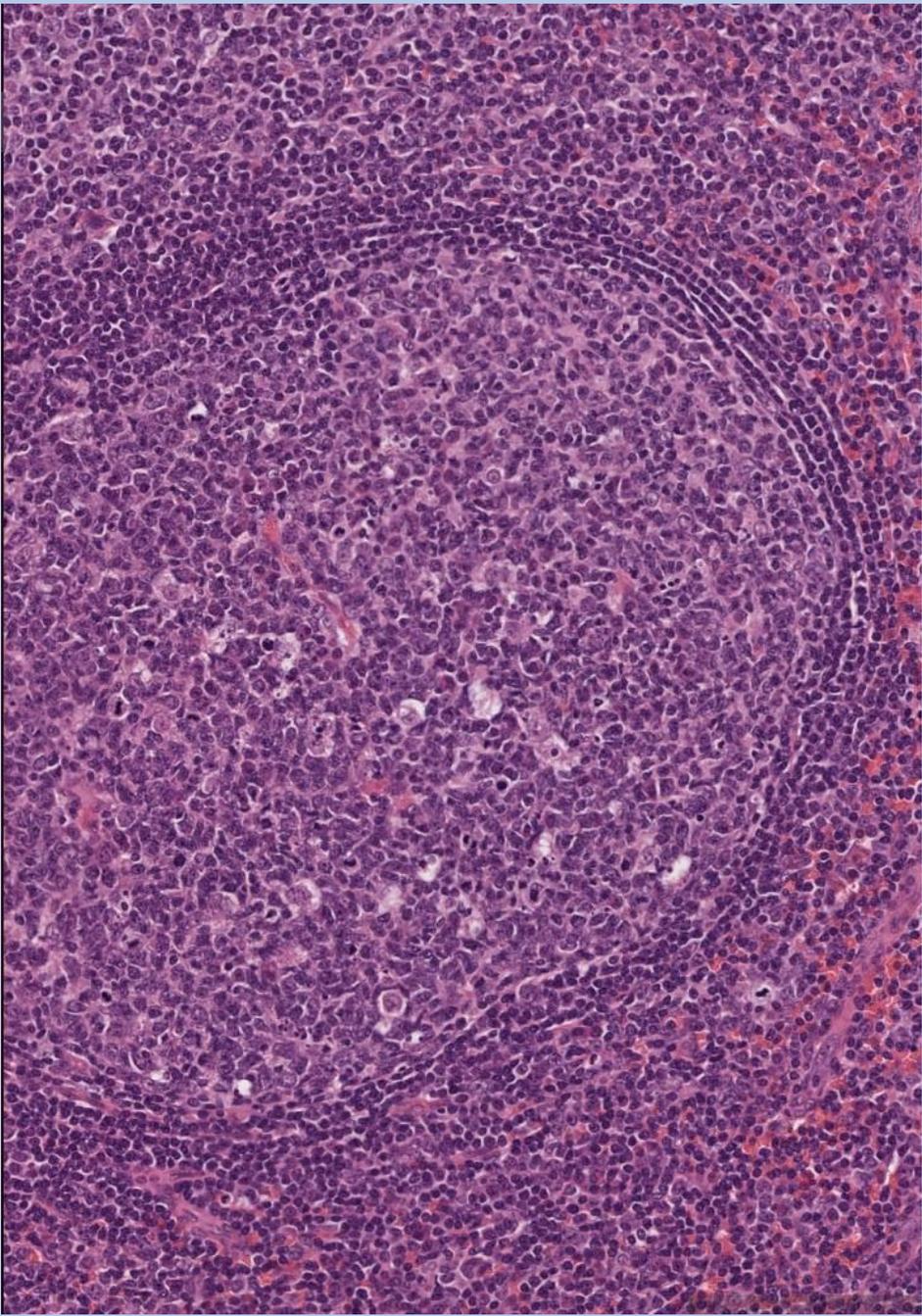

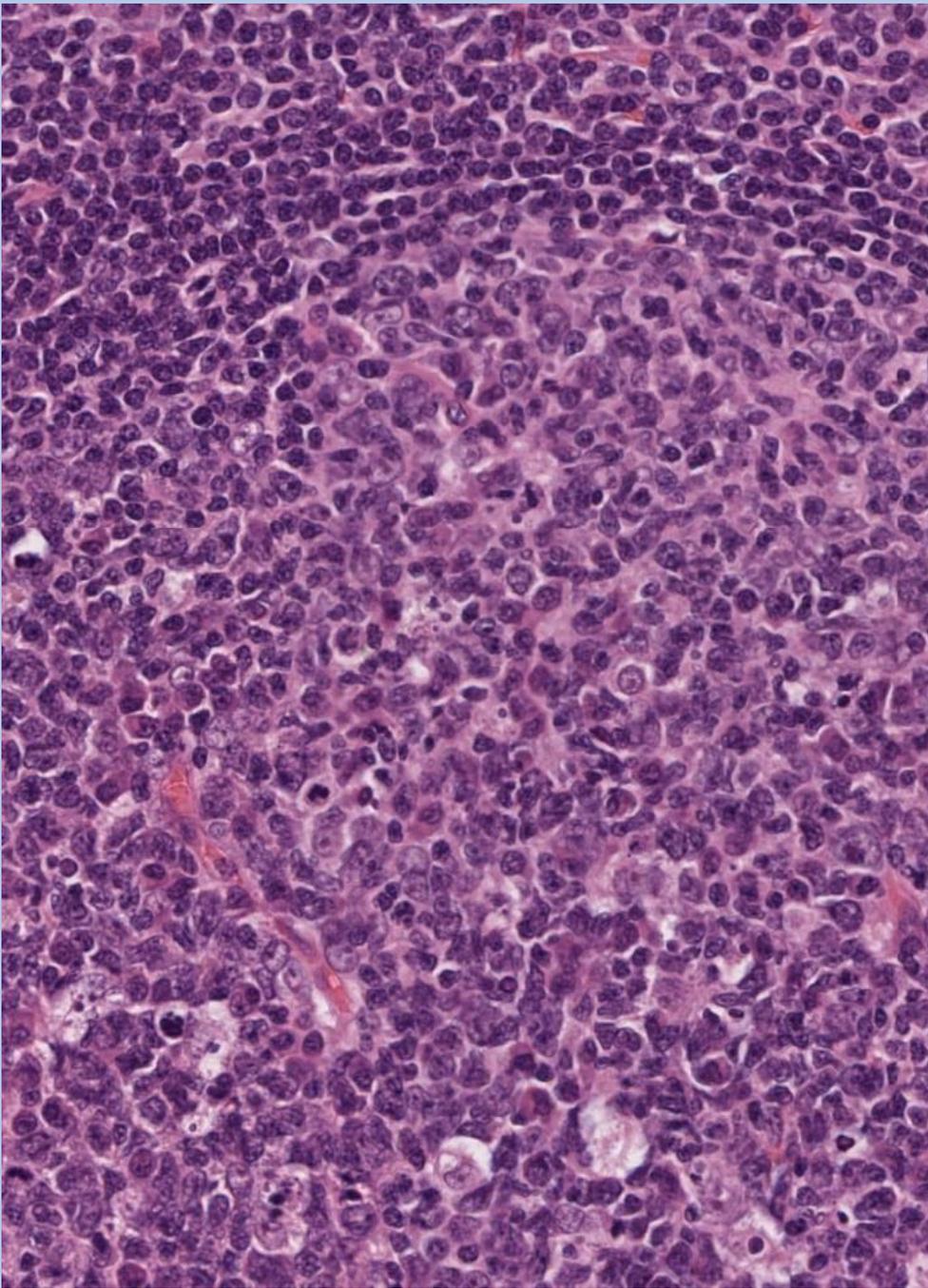

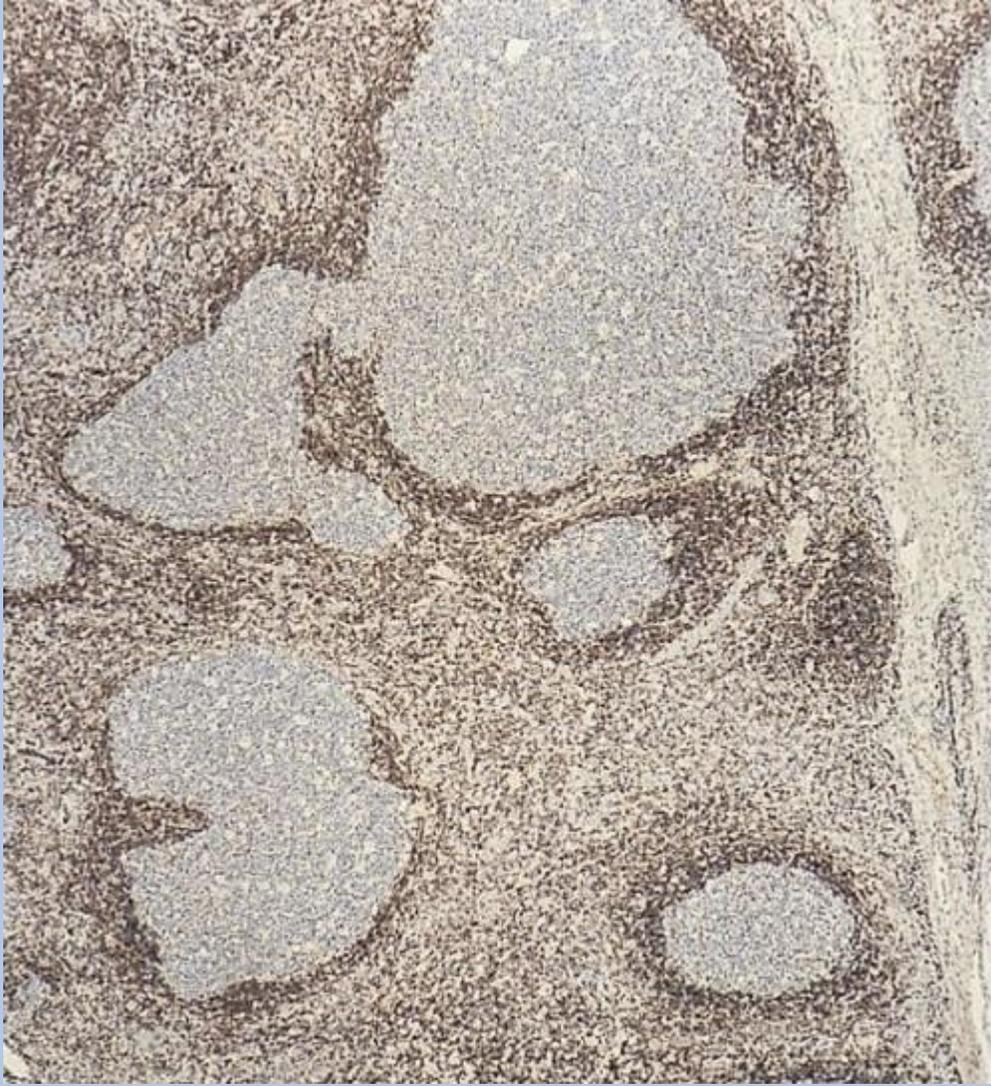

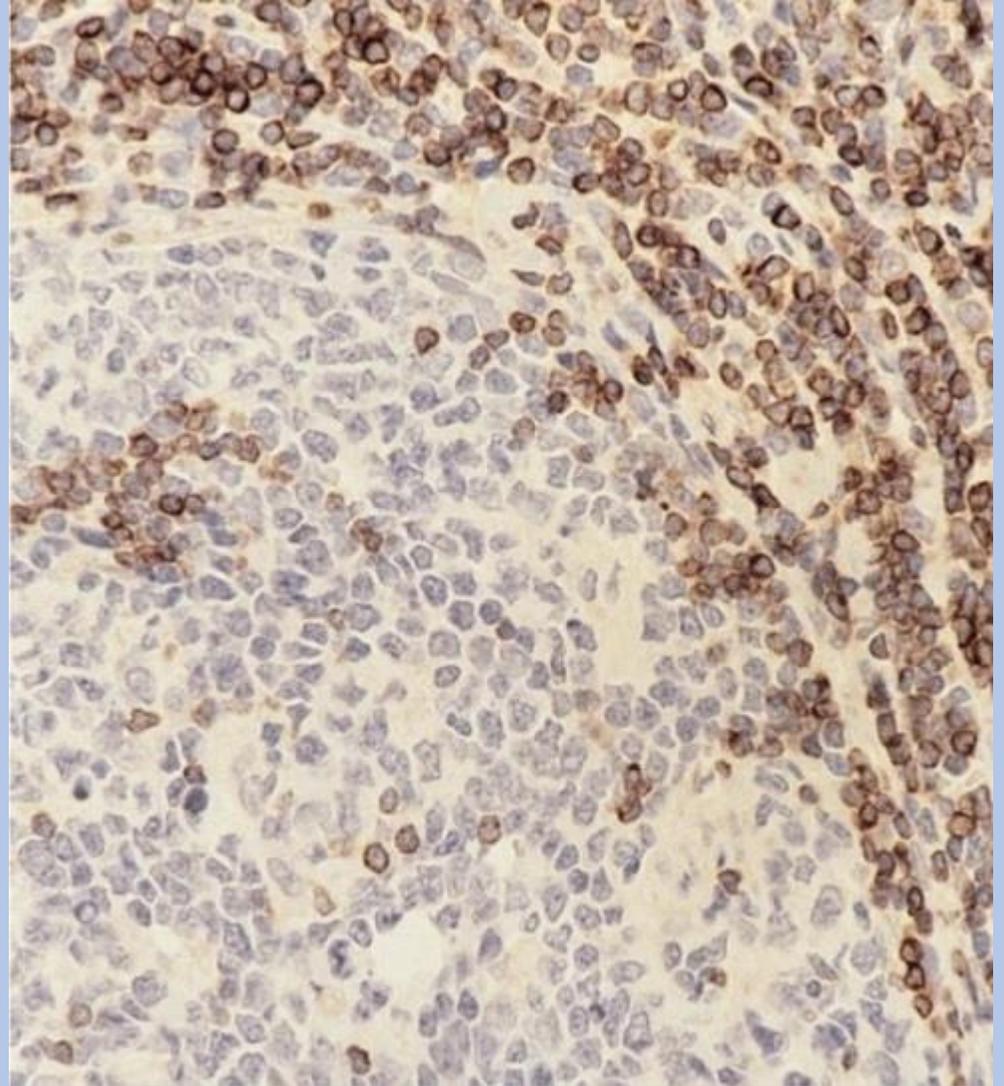

Bcl-2

CASO N° 4

Mujer de 53 años.

Consulta por aumento de volumen axilar izquierdo.

Se interviene quirúrgicamente, se envían a biopsia 9 nódulos de 1 a 4 cm de diámetro.

La foto macro corresponde al nódulo de mayor tamaño, histológicamente todos son similares.

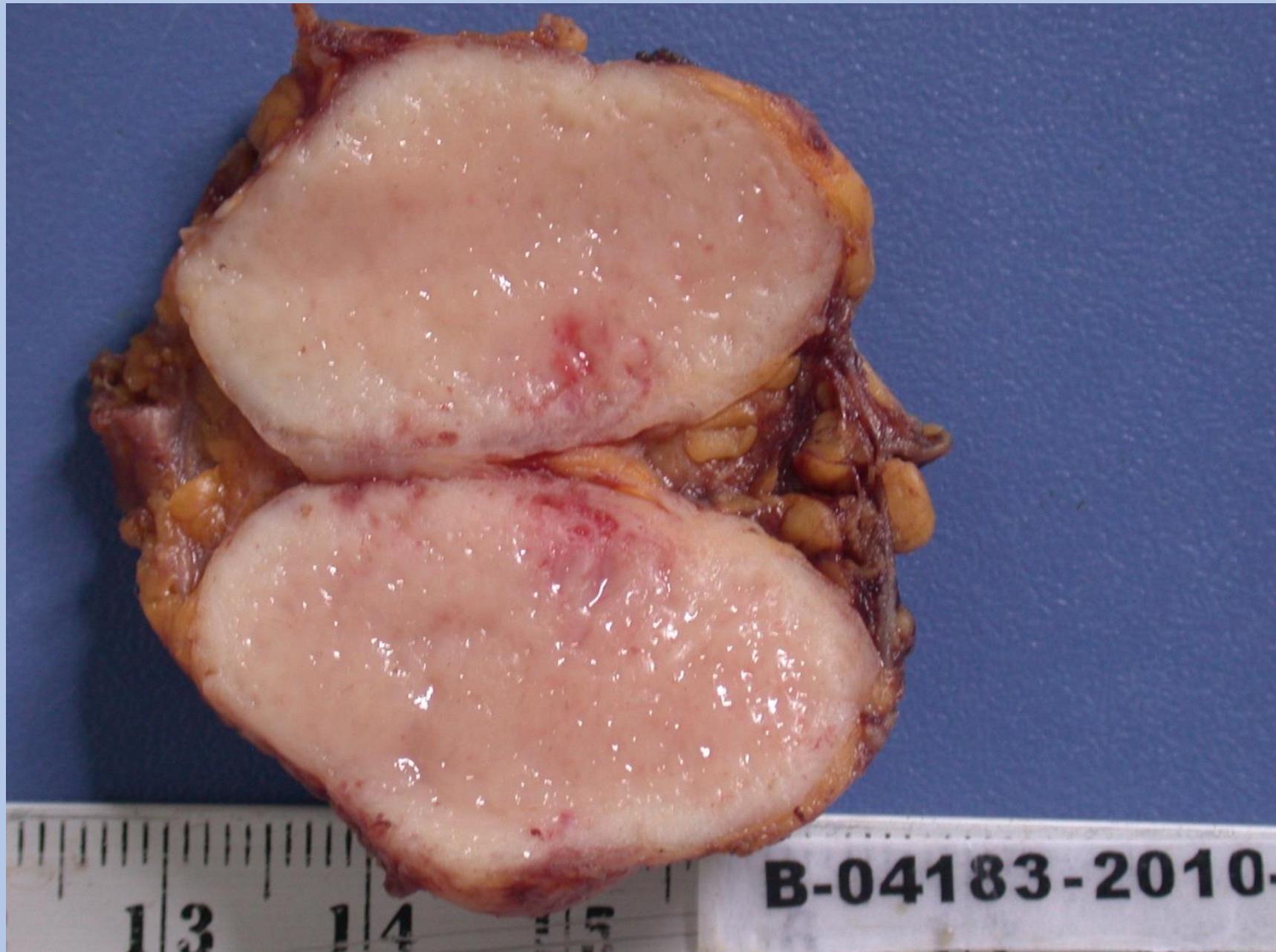

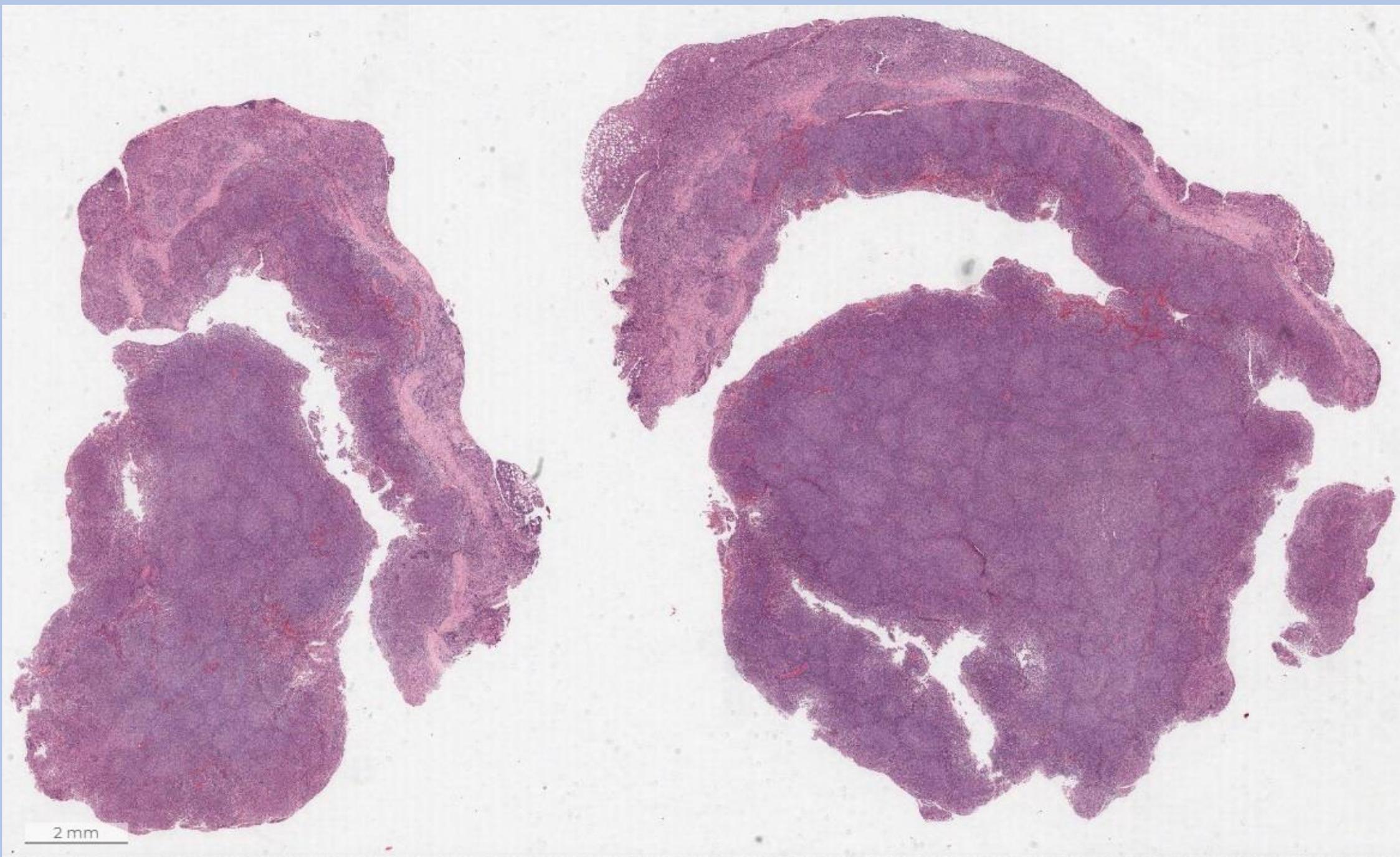

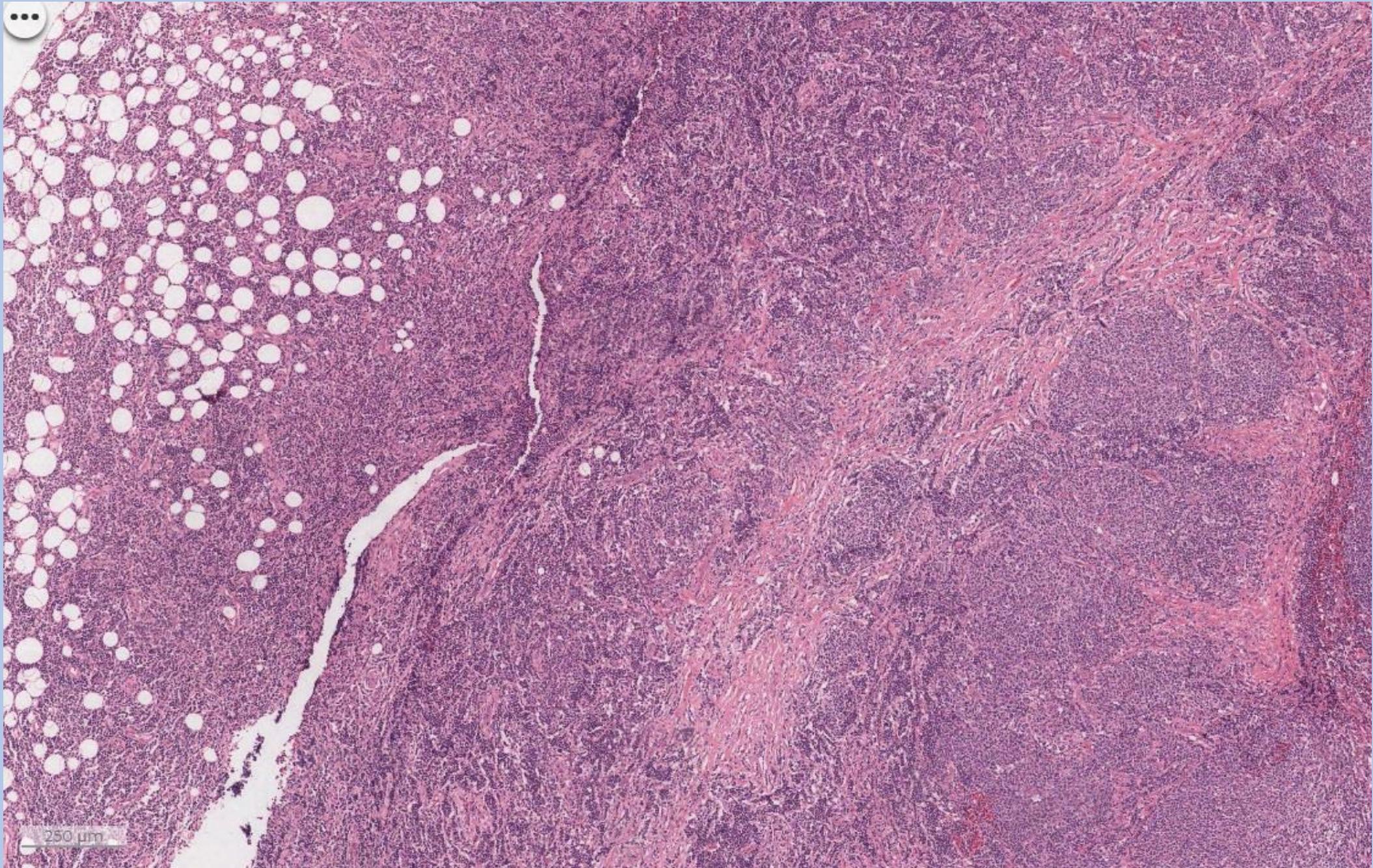

250 μm



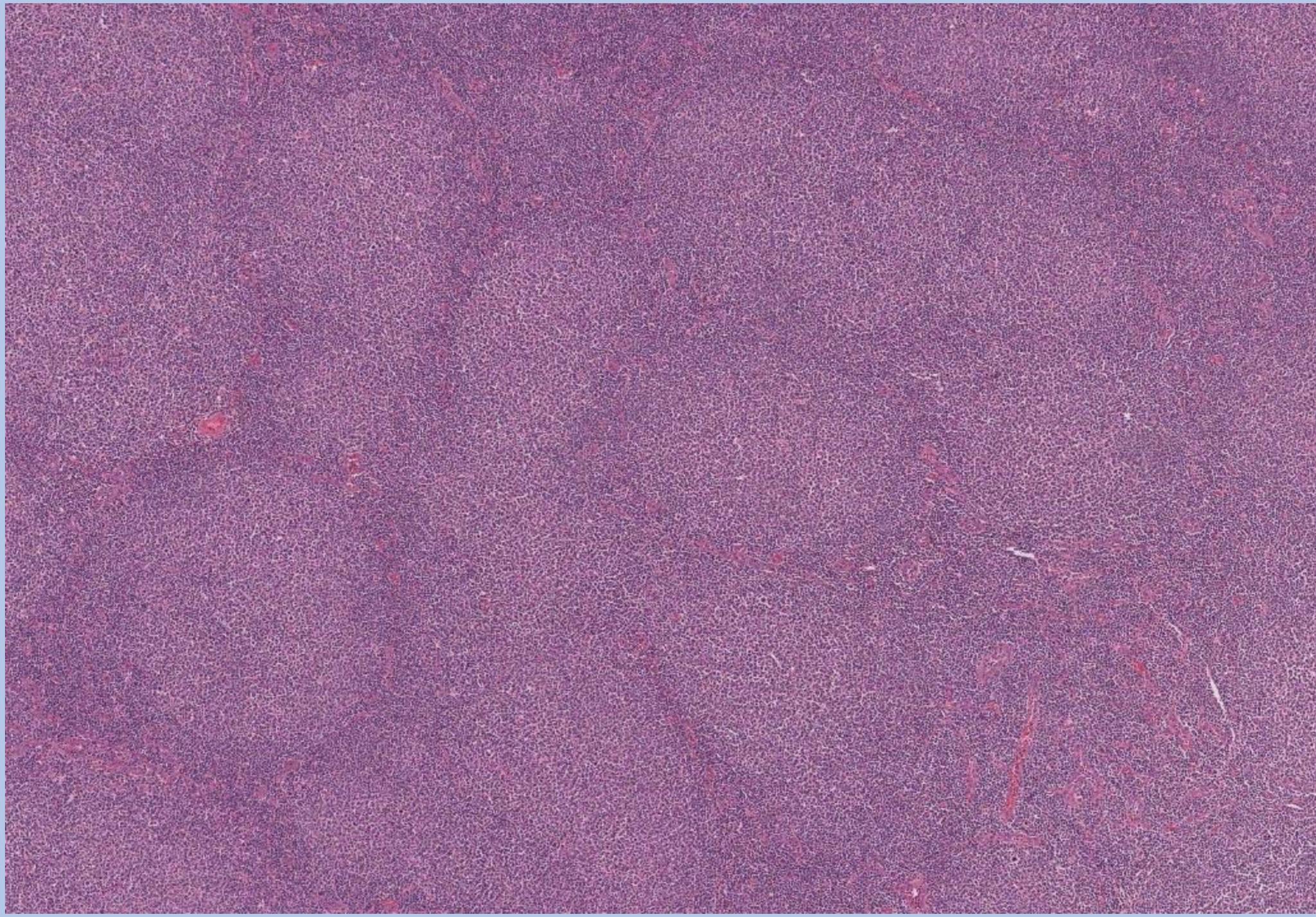

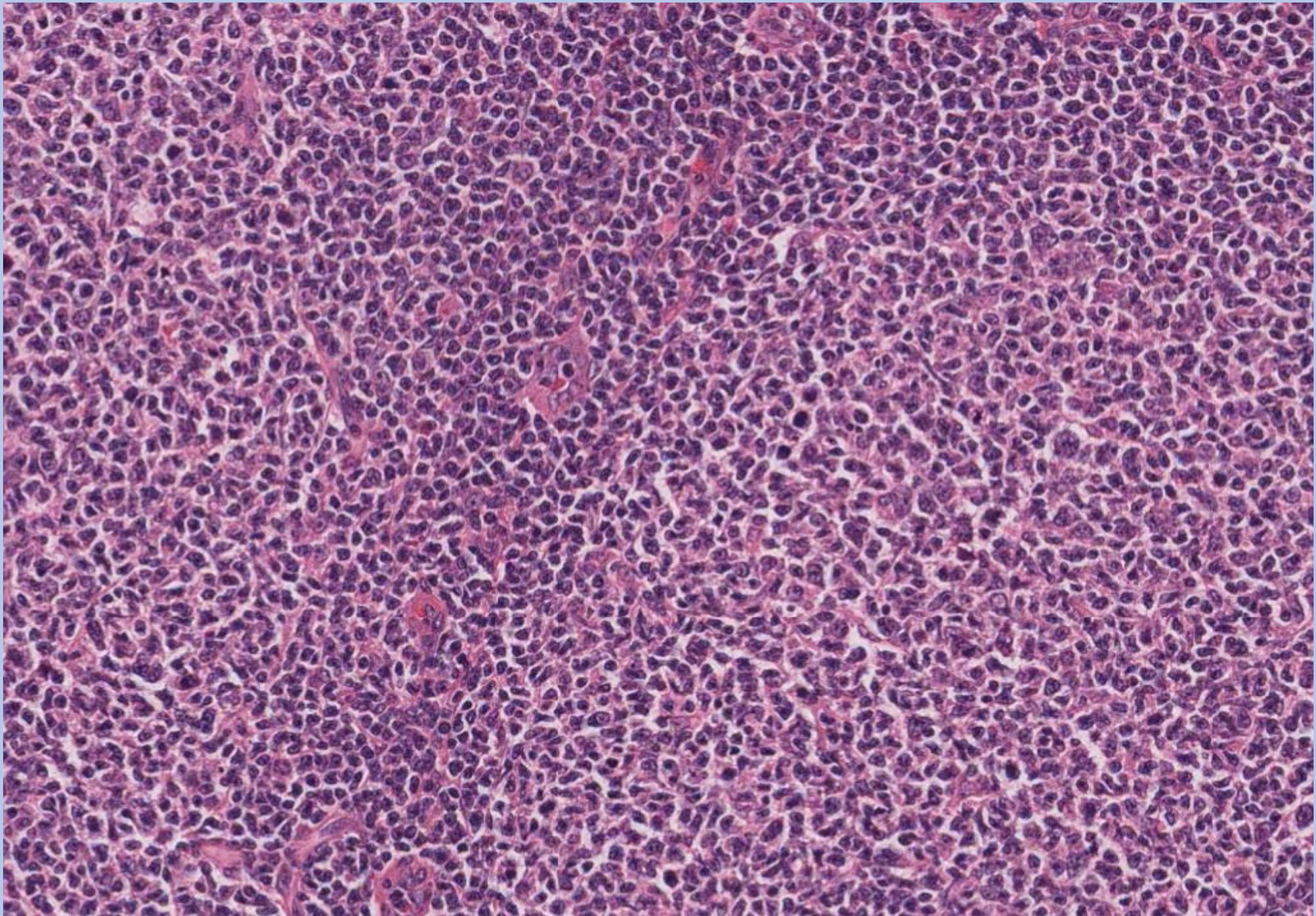

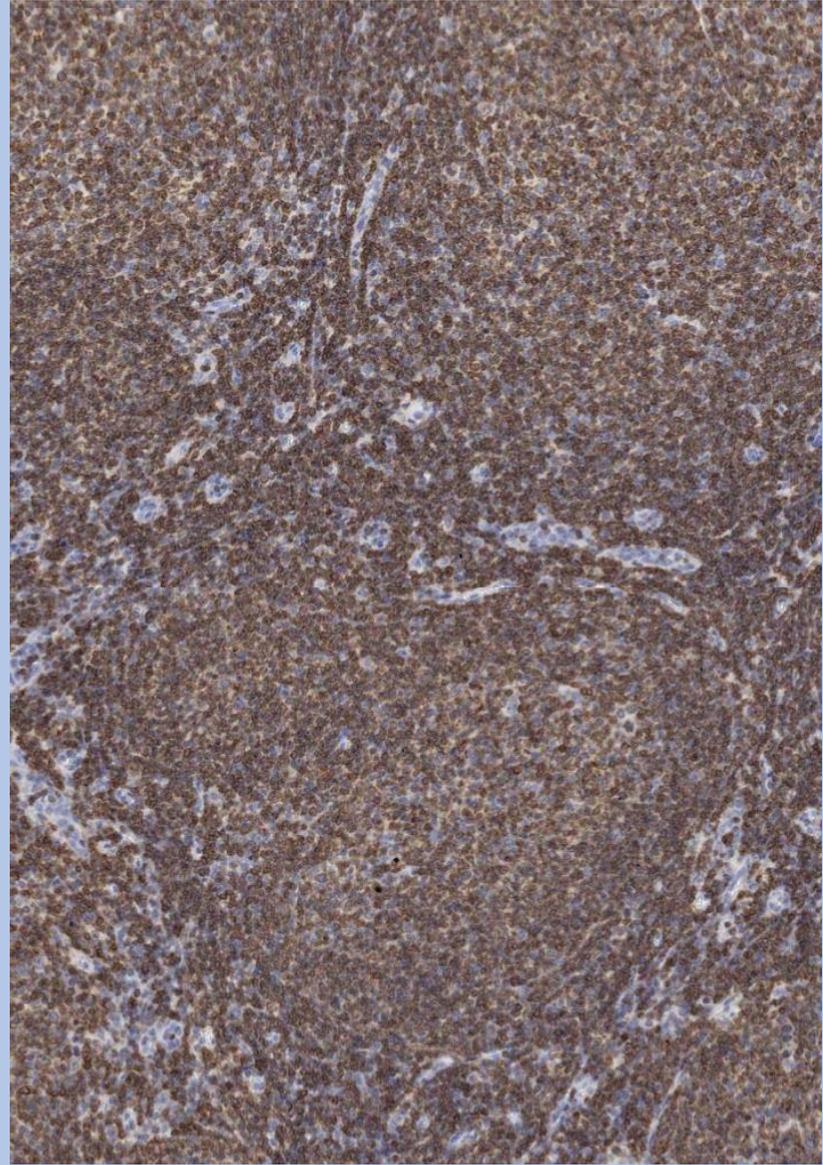

Bcl-2



CD20



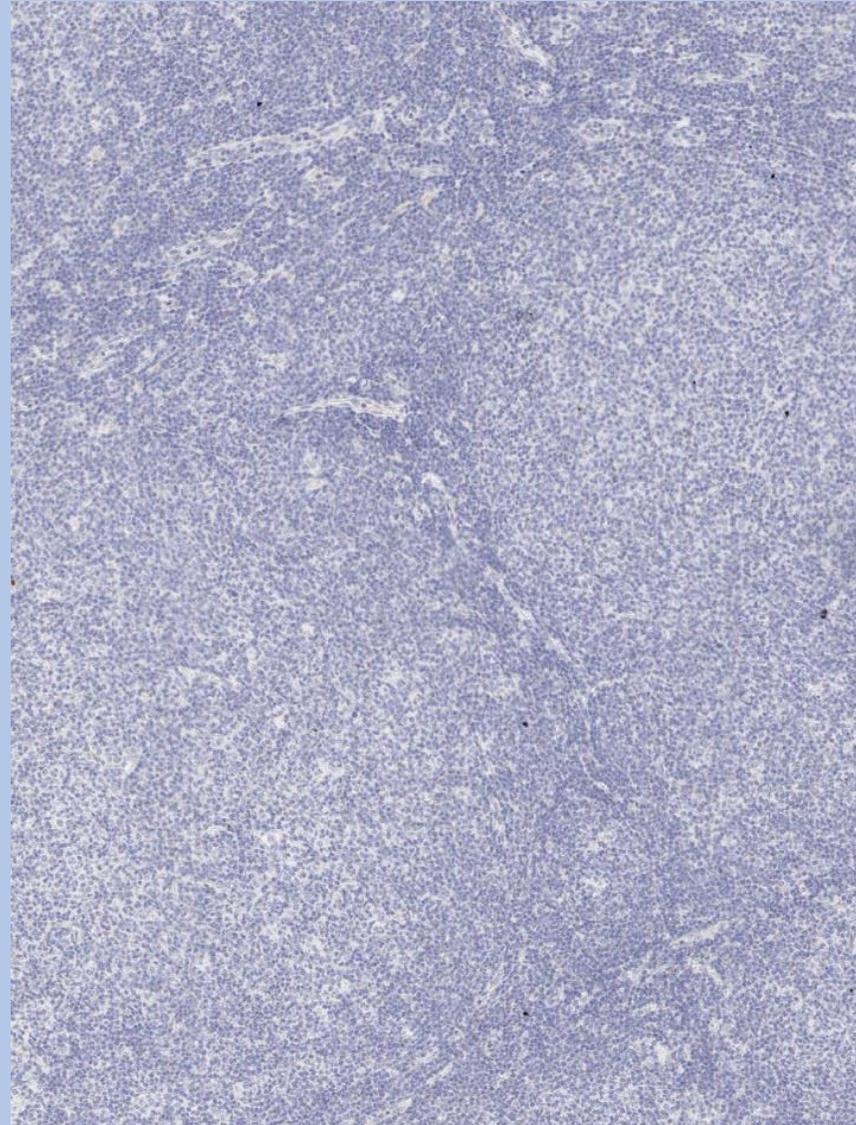

CD3

CASO N° 5

Mujer de 92 años.

Presenta un tumor de fosa nasal izquierda.

Se envía a biopsia muestra de tejido tumoral blanquecino blando de 1,5 x 1 cm de diámetro.

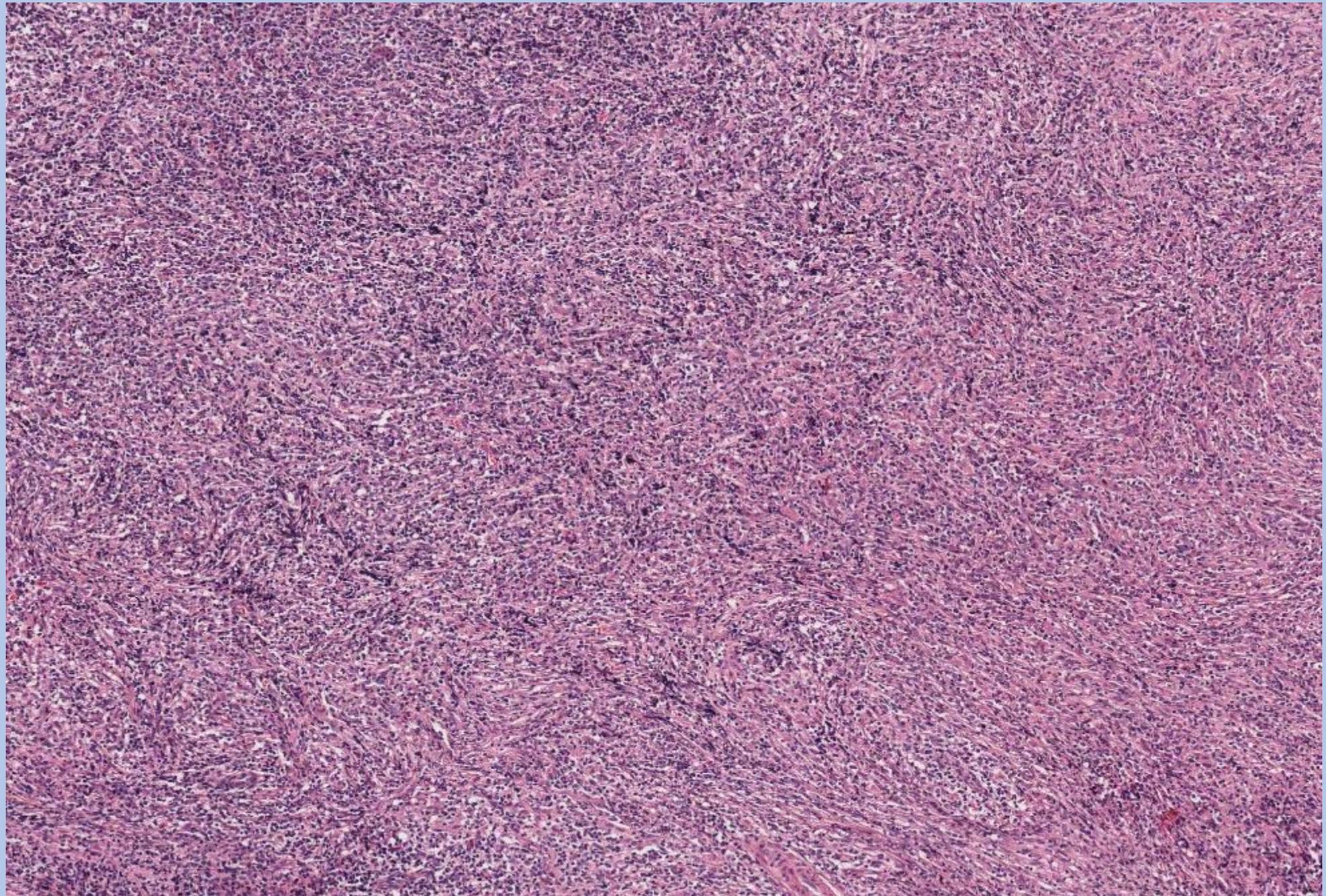

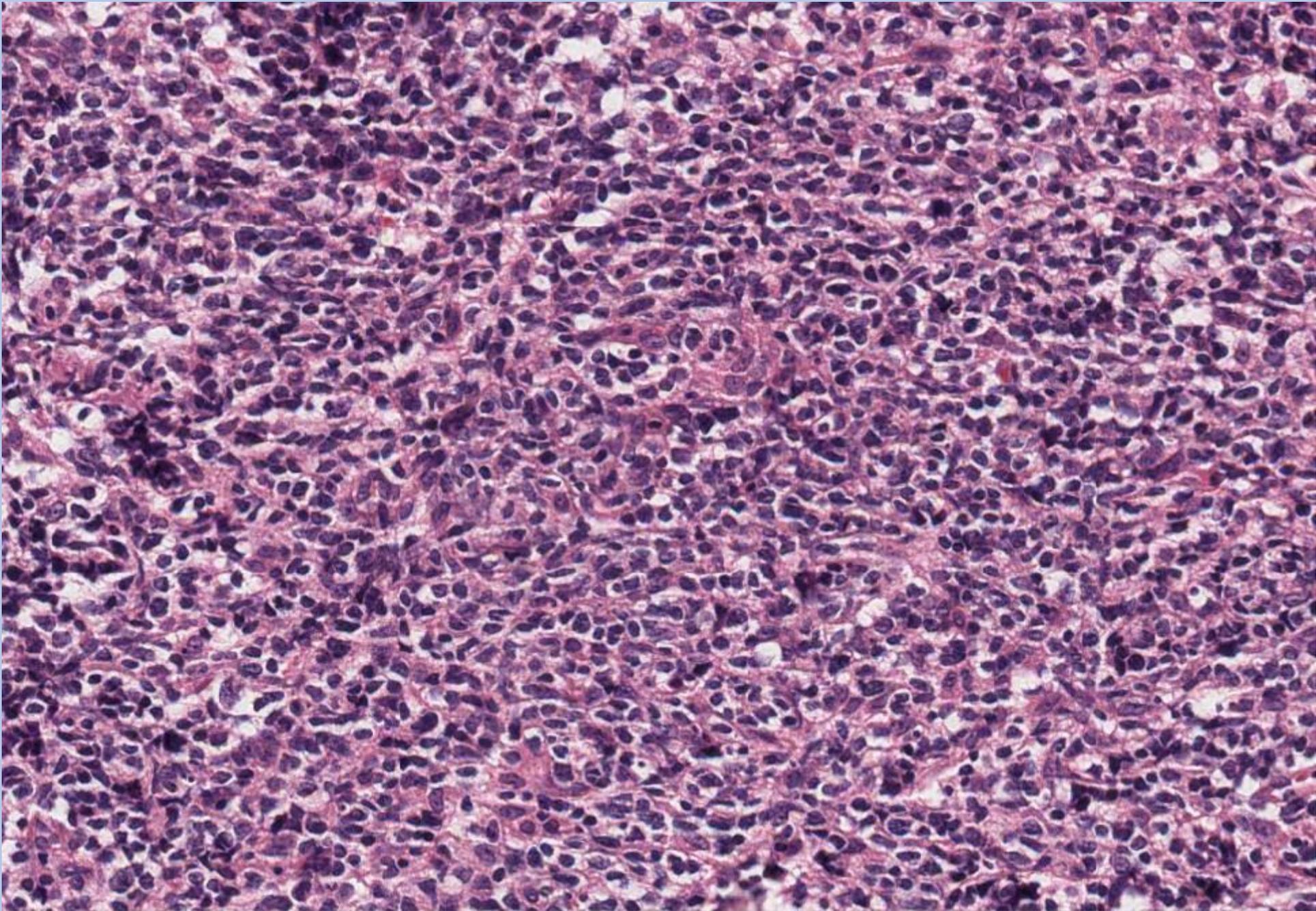

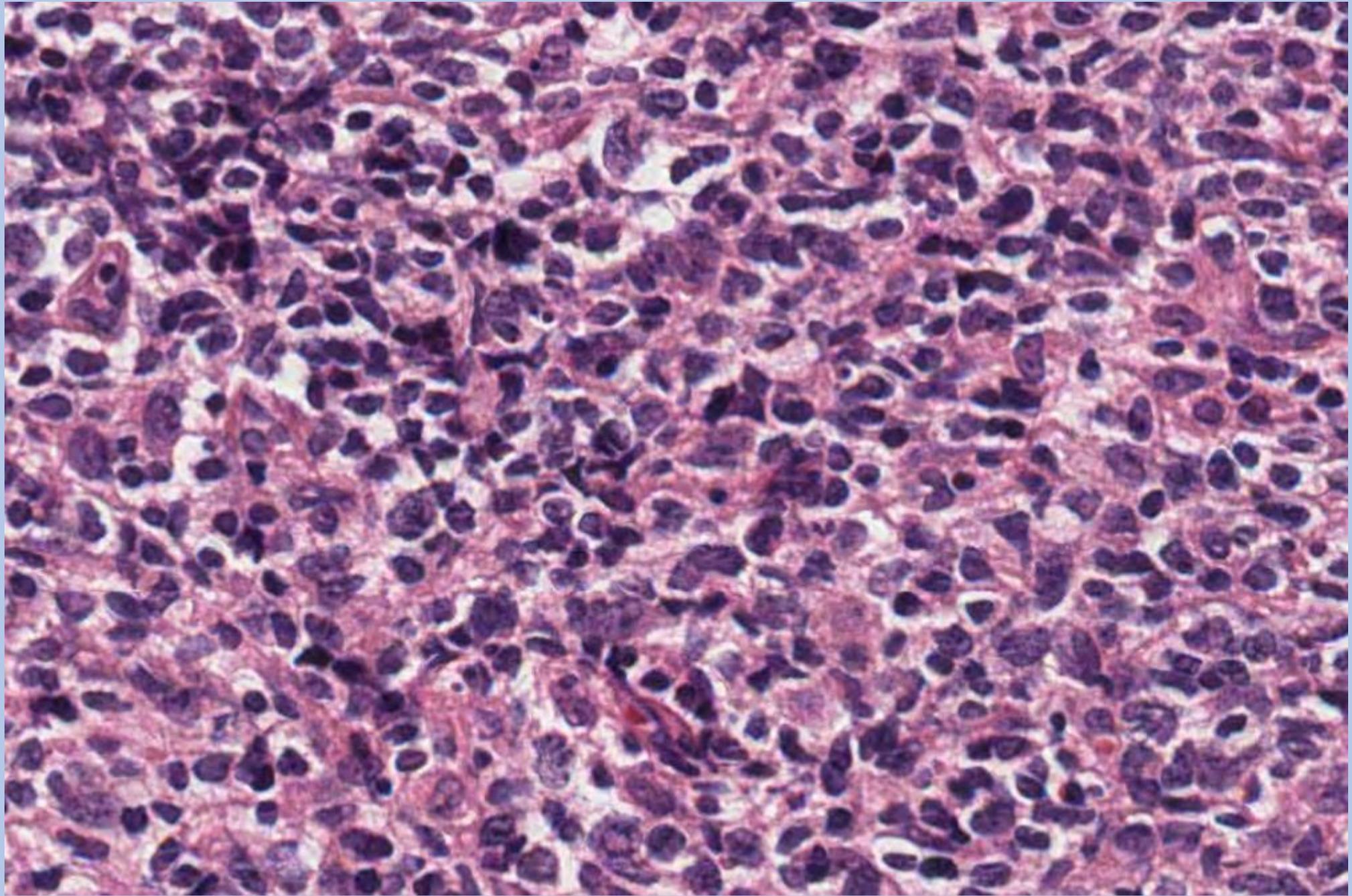

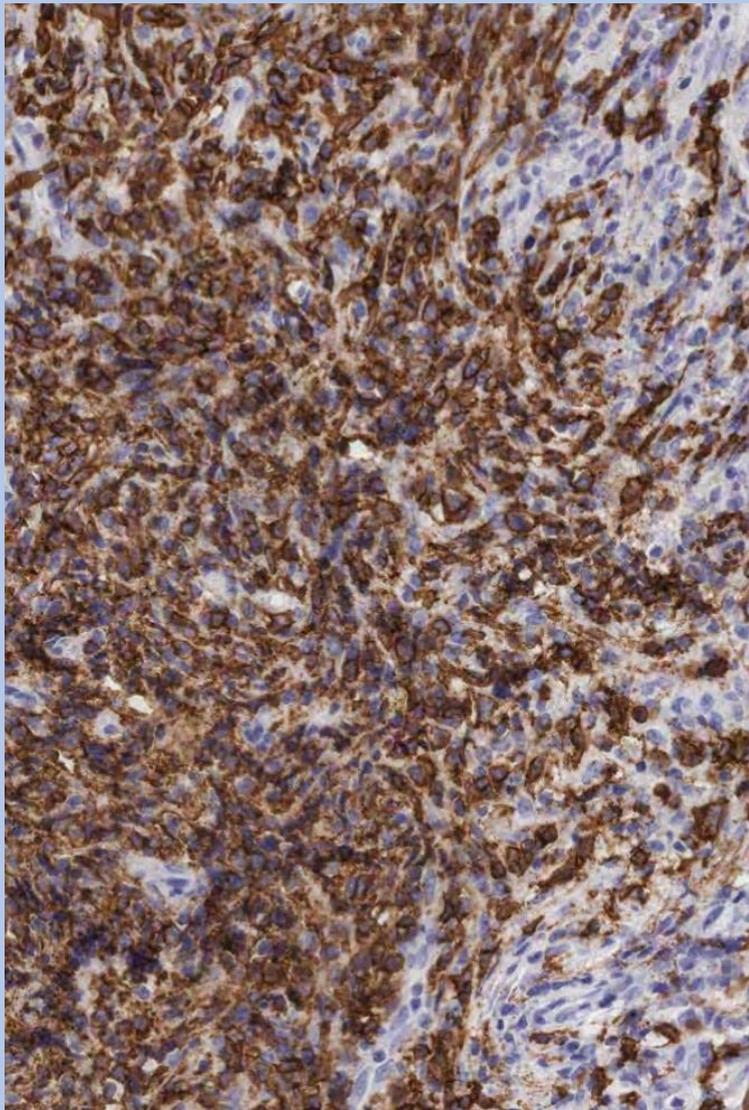

CD20



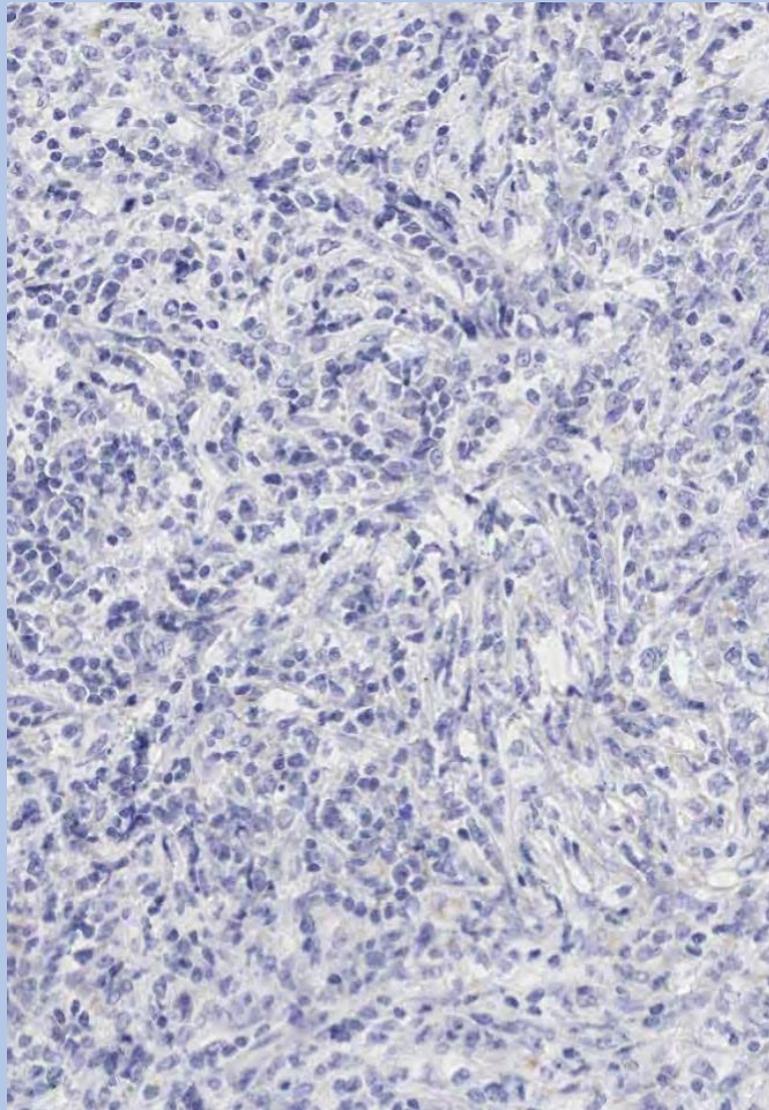

CD3

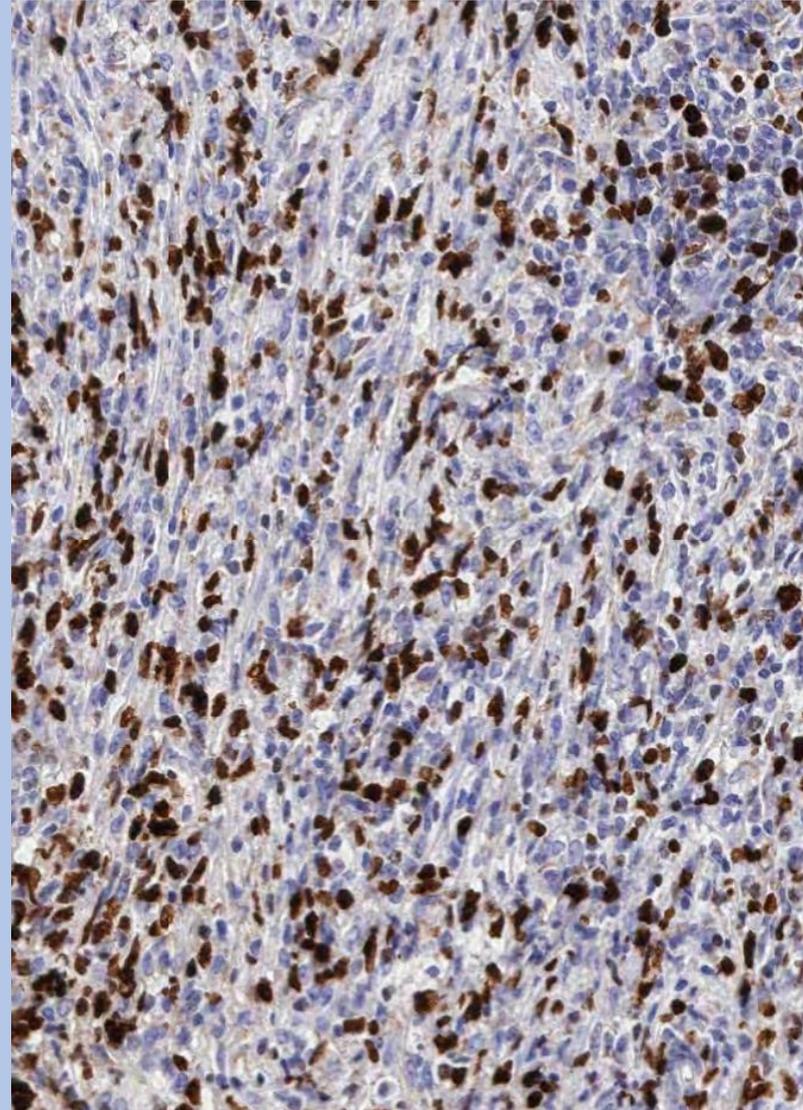

Ki67

CASO N° 6

Niña de 6 años, de procedencia rural.
Ingresa para estudio por tumor abdominal.
Quirúrgicamente se extrae un fragmento del tumor.

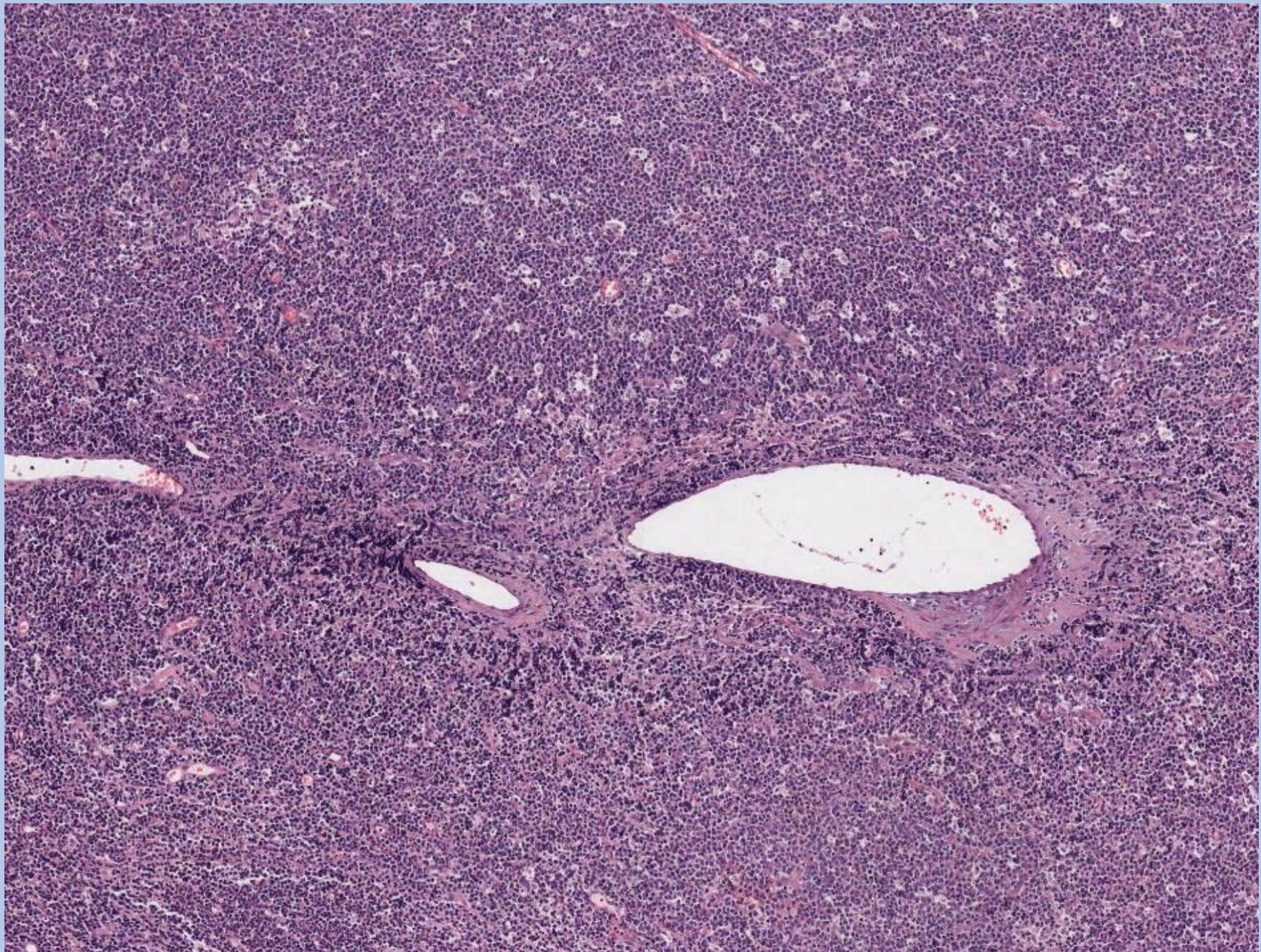

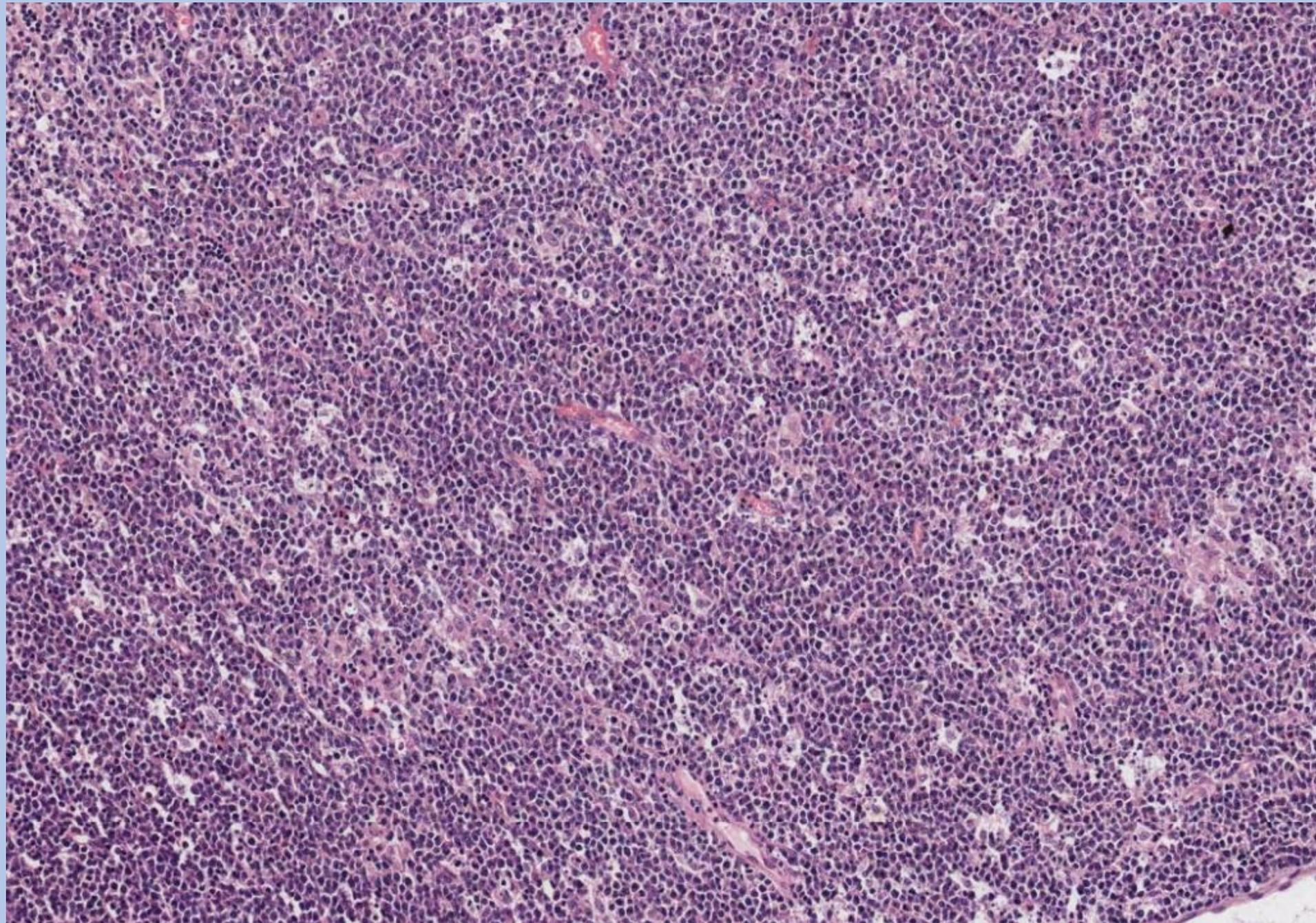

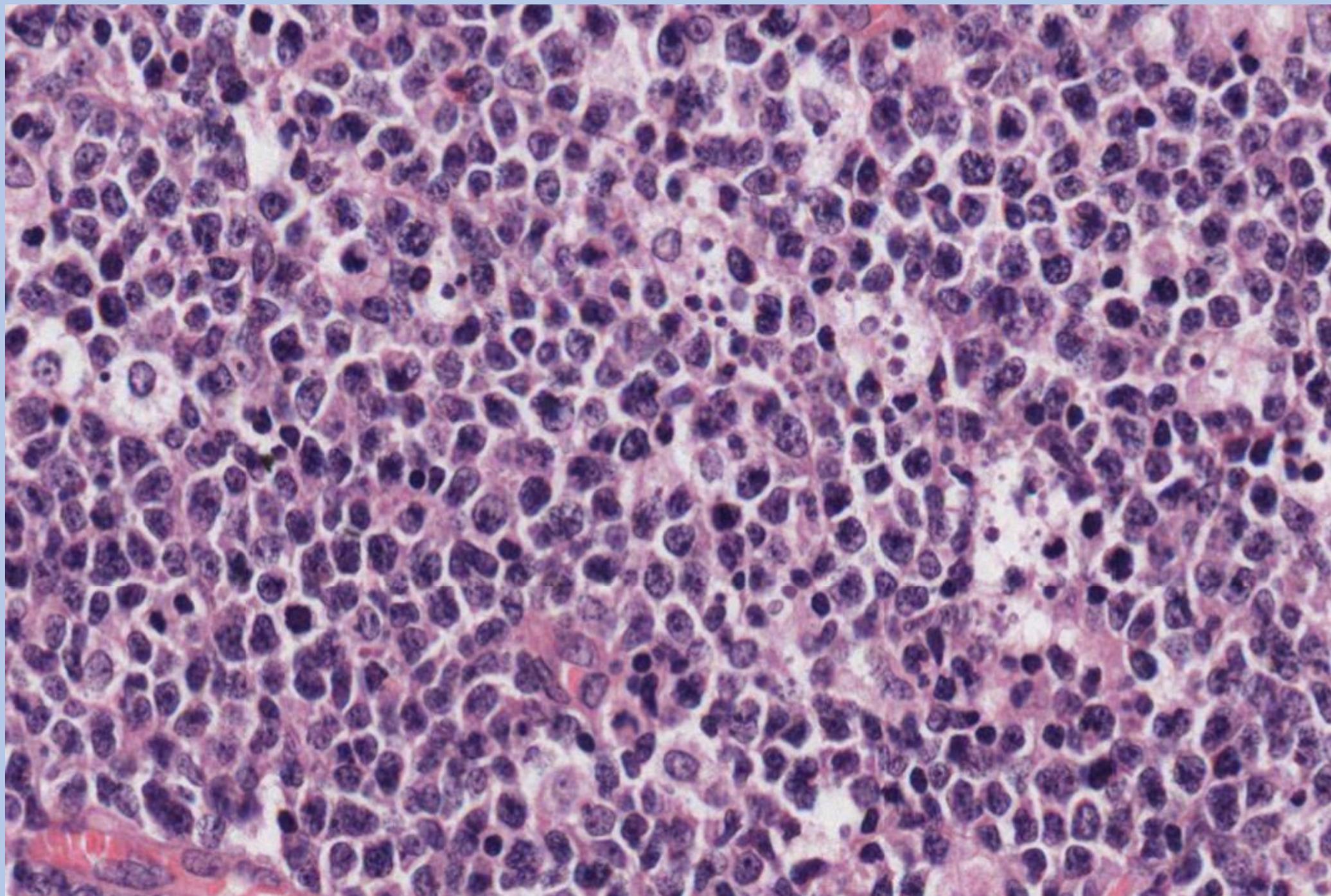

CD20



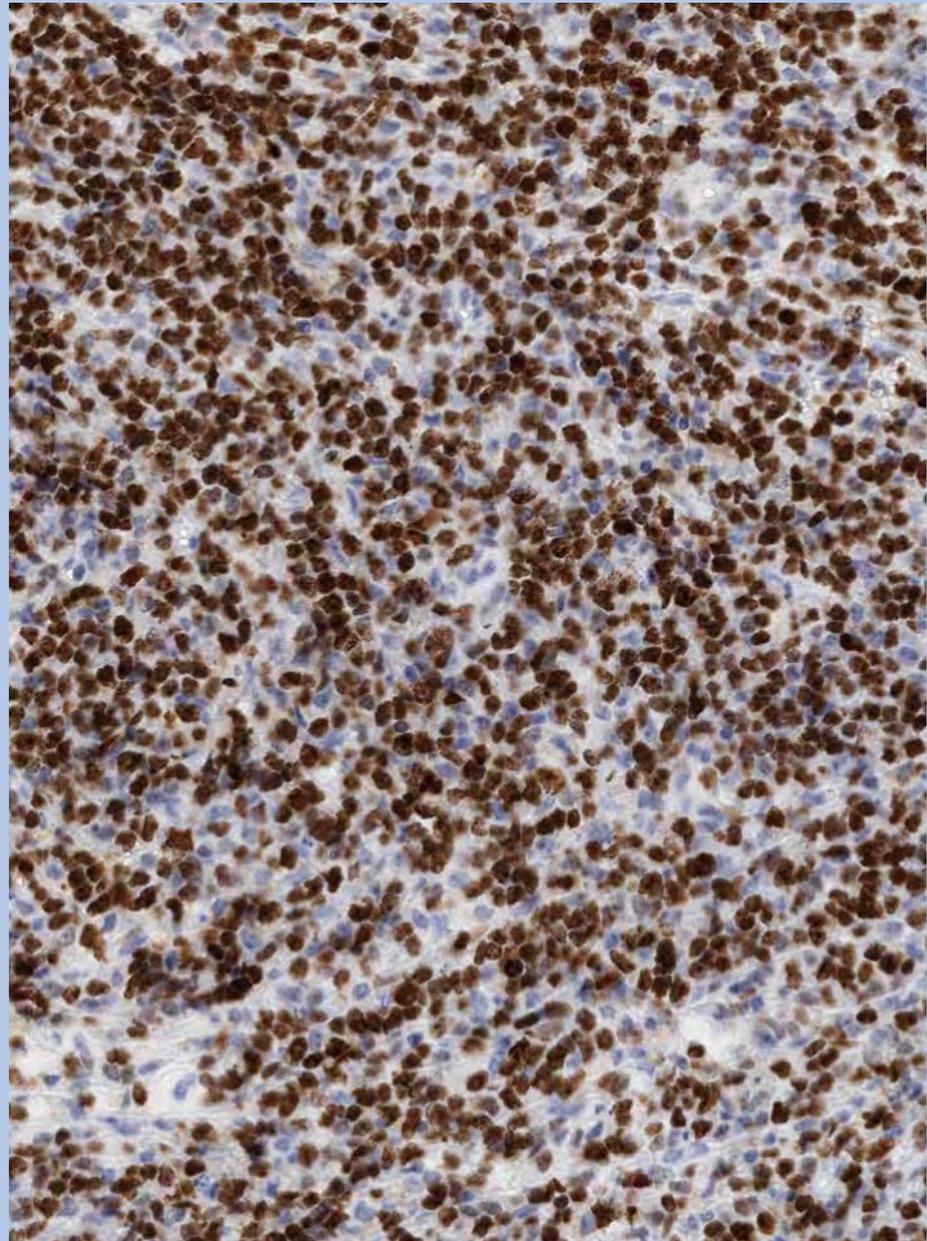

Ki67